

# Chronic Granulomatous Disease with Associated IgG4-Related Disease: A Case Report and Review of the Literature

**Javad Enayat**

Shahid Beheshti University of Medical Sciences

**Mazdak Fallahi**

Shahid Beheshti University of Medical Sciences

**Mehmaz Mesdaghi**

Shahid Beheshti University of Medical Sciences

**Saeid Sadr**

Shahid Beheshti University of Medical Sciences

**Maryam Kazemi Aghdam**

Shahid Beheshti University of Medical Sciences

**Maryam Parvizi**

Shahid Beheshti University of Medical Sciences

**Seyyedeh Narjes Ahmadizadeh**

Shahid Beheshti University of Medical Sciences

**Mitra Khalili**

Shahid Beheshti University of Medical Sciences

**Seyed Yasin Tabatabaeimehr**

Alborz University of Medical Sciences

**Mohammad Faranoush**

Iran University of Medical Sciences

**Mahnaz Jamee** (✉ [jamee@sbmu.ac.ir](mailto:jamee@sbmu.ac.ir))

Shahid Beheshti University of Medical Sciences <https://orcid.org/0000-0002-0732-9170>

**Zahra Chavoshzadeh**

Shahid Beheshti University of Medical Sciences

---

## Case report

**Keywords:** IgG4-related disease, IgG4RD, chronic granulomatous disease, CGD, pulmonary, mass, inborn errors of immunity

**Posted Date:** July 8th, 2021

**DOI:** <https://doi.org/10.21203/rs.3.rs-673553/v1>

**License:** © ⓘ This work is licensed under a Creative Commons Attribution 4.0 International License. [Read Full License](#)

---

# Abstract

## Background

IgG4-related disease (IgG4RD) may initially present with pulmonary pseudotumor, making the diagnosis challenging particularly in patients prone to granulomatous inflammation. Here, we describe the first case of chronic granulomatous disease (CGD) with associated IgG4RD.

## Case presentation

An 8.5-year-old male was hospitalized two years ago with exertional dyspnea, mild cough, chest pain, and nocturnal sweating and was found to have a tumor-like mass in the right lung. The histopathologic findings were consistent with non-necrotizing granulomatous inflammation, central neutrophilic micro-abscess, and extensive peripheral fibrosis without any evidence for acid-fast bacilli or fungal elements. Treatment with prednisolone resulted in considerable symptom resolution. After 15 months, following the discontinuation of prednisolone by the patient, symptoms recurred, gradually exacerbated, and he developed anorexia and weight loss. The next chest spiral computed tomography (CT) scan showed a larger mass in the right lung, right lung collapse, and mediastinal metastasis. The abdominal ultrasound and CT scan were normal. In laboratory evaluation, low counts of B and T cells, normal natural killer (NK) cells, high levels of IgG4, and high inflammatory markers were detected. The nitro blue tetrazolium (NBT) test was zero in two consecutive evaluations. In virtue of high IgG4 level, the immunostaining of lung specimen was performed which was inconclusive for IgG4+ cells, and staining for CD138 was not available. He was diagnosed with concurrent CGD and IgG4RD, but progressed to respiratory failure and died despite the reinstatement of steroid therapy.

## Conclusions

The overlap between inborn errors of immunity (IEIs) and IgG4RD is not common. Further studies to investigate IgG subsets among IEI patients can help elucidate clinicopathological correlations between these two immune-mediated disorders.

## Background

Chronic granulomatous disease (CGD) is a group of inherited disorders of phagocytes, resulting from mutations in the components of the NADPH oxidase complex, reduced or absent oxygen radical synthesis, and impaired killing of intracellular bacteria and fungi (1). CGD patients typically present with recurrent life-threatening infections and granulomatous inflammatory responses in multiple organs, particularly the lungs (2). It is estimated that pneumonia and chronic pulmonary disorders complicate more than half of the CGD patients and are the major reasons for hospitalization (3, 4). The chronic inflammatory response may show up as granuloma formation and pulmonary fibrosis, particularly in long-term disease (5, 6). Lung granulomas, depending on their location, may manifest as obstructive airway disease and can mimic pulmonary tumor or fungal mass (7).

IgG4-related disease (IgG4RD) is a systemic inflammatory disorder, characterized by infiltration of IgG4<sup>+</sup> plasma cells in different tissues, fibrotic change, and often elevated serum IgG4 (8). Pulmonary involvement of IgG4RD may be asymptomatic or mild at presentation and include hilar or mediastinal lymphadenopathies, nodules, bronchiectasis, pleural disorders, and neoplasia or interstitial lung disease mimicker lesions (9, 10). The latter is clinically important in the differential diagnosis of lung mass, particularly in patients with immunologic abnormalities.

There are few studies in the literature reporting patients with both IgG4-RD and inborn errors of immunity and the association between these two immune-mediated disorders is barely understood. Herein, we presented the first report of pediatric IgG4RD and chronic granulomatous disease (CGD).

## Case Presentation

An 8.5-year-old male presented with complaints of dyspnea. He was the third child of non-consanguineous parents and the family history was unremarkable.

He was hospitalized two years ago with exertional dyspnea, mild cough, chest pain, and nocturnal sweating and was found to have a tumor-like mass in the right lung. In the chest MRI obtained at the last admission, the mass had a diameter of 52\*15\*61 millimeters with invasion to atria, completely obstructing the right upper lobe bronchus and both right pulmonary veins.

The histopathologic findings were consistent with non-necrotizing granulomatous inflammation, central neutrophilic micro-abscess, and extensive peripheral fibrosis without any evidence for acid-fast bacilli or fungal elements.

Treatment with prednisolone resulted in considerable symptom resolution. After 15 months, following the discontinuation of prednisolone by the patient, symptoms recurred, gradually exacerbated, and he developed anorexia and weight loss.

On the physical examination, respiratory distress, absent sound on auscultation, and dullness on percussion of the right lung were detected. The chest spiral computed tomography (CT) scan showed a large mass in the right lung, right lung collapse, and mediastinal metastasis (**Figure 1**). The abdominal ultrasound and CT scan were normal.

In laboratory evaluation, the complete blood count, leukocyte differentiation, lactate dehydrogenase, and liver function tests were normal, however, inflammatory markers (erythrocyte sedimentation rate (ESR): 112, C-reactive protein (CRP):108) were high.

In immunologic workup, low T CD3<sup>+</sup>, low T CD4<sup>+</sup>, low T CD8<sup>+</sup>, low B CD19<sup>+</sup>, low T CD20<sup>+</sup>, and normal NK cells were detected and serum immunoglobulin levels included IgG: 2530, IgM: 178, IgA: 151, IgG1: 1885, IgG2: 561, IgG3: 32, and IgG4: 311 (normal range: 2.3-189) (**Table 1**). The nitro blue tetrazolium (NBT) test was zero in two consecutive evaluations. In virtue of high IgG4 level, the immunostaining of lung specimen was performed which was inconclusive for IgG4<sup>+</sup> cells, and staining for CD138 was not available.

He was eventually diagnosed with concurrent CGD and IgG4RD, but progressed to respiratory failure and died despite the reinstatement of steroid therapy.

## Discussion And Conclusions

In this study, we presented the first report of pediatric IgG4RD and chronic granulomatous disease (CGD). The patient presented with dyspnea, mild cough, chest pain, and progressive dyspnea and had a tumor-like mass in the right lung, obstructing the airways. Following immunologic evaluation, he was diagnosed with CGD with high serum levels of IgG4. Although the histopathologic findings of lung mass were non-specific, we assume IgG4RD as the underlying etiology.

In recent years, some studies reported patients with both IgG4-RD and variable types of inborn errors of immunity (**Table 2**). In 2013, Langan reported a 65-year-old female who was previously diagnosed with the autoimmune lymphoproliferative syndrome (ALPS) with *FAS* mutation (c. 1074delT, p. L278fs\*). She had diffused pancreatic lesion, salivary gland enlargement, and right eye proptosis due to the prominence of lacrimal glands. In the microscopic evaluation of lacrimal glands, dense lymphocytic infiltration and a high number of IgG4 positive plasma cells were observed. The pancreatic lesion was eventually diagnosed as autoimmune pancreatitis and improved by steroid therapy (11).

Another ALPS patient with associated IgG4RD was recently described by Van de ven et al (12). A 26-year-old male presented with lymphadenopathy, splenomegaly, and multiple renal masses. Renal biopsy exhibited monomorphic infiltration of T CD3<sup>+</sup> lymphocytes and tubular damage. In immunologic evaluation, hypergammaglobulinemia, high serum cobalamin, interleukin (IL)-2 receptor, IL-10, and Fas ligand were identified and the genetic study confirmed the diagnosis of ALPS. He later developed acute pancreatitis and became resistant to rapamycin. The pancreatic biopsy showed lobular fibrosis and infiltrates containing eosinophils, T CD4<sup>+</sup> lymphocytes, and plasma cells (mainly IgG4 positive) and the diagnosis of IgG4RD was established. To clarify the association between IgG4RD and ALPS, they also measured IgG4 in 18 ALPS-FAS patients and found elevated IgG4 in four patients, although at lower levels than the index patient.

The underlying immune dysregulation in ALPS, including reduced tumor necrosis factor alpha (TNF- $\alpha$ ) expression and apoptosis of immune cells, and altered T helper 2 and T regulatory profile may explain the clinical association with IgG4RD (11). In addition, *Fas* mutation itself may contribute to the development of autoantibody-producing plasmablasts and a specific population of T cells (CD4<sup>+</sup>granzyme A<sup>+</sup>), mediating fibrosis (12). Although most of the patients with ALPS represent high levels of IgG (78.5%) (13), in those with organ lymphocytic infiltration and refractoriness to treatment, it would be reasonable to look for high levels of IgG4 and possibly IgG4RD.

In 2015, Rapisarda et al. reported a 43-year-old male initially presented with cholestatic jaundice, pancreatic mass, and hepatomegaly. Later, he developed atypical interstitial pneumonitis, pulmonary nodules, lymphadenopathy, and splenomegaly with associated severe lymphopenia (including reduced CD4<sup>+</sup> T cell level), hypergammaglobulinemia, and increased inflammatory markers. The symptoms improved by the administration of glucocorticoids but recurred three years later. He also suffered from tubulointerstitial nephritis, decreased renal function, and hypocomplementemia. He was finally diagnosed with idiopathic CD4 lymphocytopenia and IgG4RD and treated with prednisolone.

The first report of IgG4RD in a pediatric patient with immunodeficiency was presented by Szczawinska-Poplonyk et al (14). The patient was a 7-year-old male with a history of allergic rhinitis and bronchitis who presented with fever, respiratory distress, and lymphadenopathy. Pneumonia was suspected but did not improve with intravenous antibiotics. A consolidated mass was detected through the chest CT scan and surgically removed. The histopathology showed infiltration of lymphoplasmacytes, fibrosis, and vasculitis. Laboratory workup revealed increased CD8<sup>+</sup> T cell, decreased CD4<sup>+</sup> T cell, decreased memory B cells, EBV viremia, and no autoantibodies. He was diagnosed with IgG4RD and improved without complication.

Further studies on patients with inborn errors of immunity with clinical presentations of IgG4RD is required to elucidate possible common pathologic pathway between these two immune-mediated disorders. Along with searching for possible susceptibility variants that drive class switching to IgG4 and clonal expansion of CD4<sup>+</sup> cytotoxic T cells (15), the role of epigenetic factors such as exposure to variable organisms in the

context of immunodeficiency should not be neglected. As IgG4RD is recurrent in nature, after the diagnosis was established, close monitoring of patients would prevent irreversible organ damage.

## Abbreviations

ALPS; autoimmune lymphoproliferative syndrome

CGD; chronic granulomatous disease

CRP; C-reactive protein

CT; computed tomography

ESR; erythrocyte sedimentation rate

IEIs; inborn errors of immunity

IgG4RD; IgG4-related disease

IL; interleukin

NBT; nitro blue tetrazolium

NK; natural killer

TNF- $\alpha$ ; tumor necrosis factor alpha

## Declarations

**Ethics approval and consent to participate:** Informed consent was obtained from the patient and parents of the patient prior to being included in the study.

**Consent for publication:** Written consent for publication was taken from the patient and his parents.

**Availability of data and materials:** Not applicable.

**Competing interests:** The authors declare that they have no conflict of interest.

**Funding:** The authors received no specific funding for this research.

**Authors' contributions:** ZCH, JE, and MJ contributed to the conceptualization, data curation, supervision, and writing the original draft; ZCH, JE, MF, SS, SNA, and MF diagnosed and managed the patient when he was alive. MM determined the immunologic profile, MKA and MP read the pathology sections, and MKH performed the imagings. MF, MJ, and SYT gathered patient's data. All authors read and approved the final manuscript.

**Acknowledgments:** We thank the patient and his family for their contribution to this study.

## References

1. Yu HH, Yang YH, Chiang BL. Chronic Granulomatous Disease: a Comprehensive Review. *Clinical reviews in allergy & immunology*. 2020.
2. Kulkarni M, Desai M, Gupta M, Dalvi A, Taur P, Terrance A, et al. Clinical, immunological, and molecular findings of patients with p47 phox defect Chronic Granulomatous Disease (CGD) in Indian families. *Journal of clinical immunology*. 2016;36(8):774-84.
3. Henrickson SE, Jongco AM, Thomsen KF, Garabedian EK, Thomsen IP. Noninfectious manifestations and complications of chronic granulomatous disease. *Journal of the Pediatric Infectious Diseases Society*. 2018;7(suppl\_1):S18-S24.
4. Campos LC, Di Colo G, Dattani V, Braggins H, Kumararatne D, Williams AP, et al. Long-term outcomes for adults with chronic granulomatous disease in the United Kingdom. *The Journal of allergy and clinical immunology*. 2021;147(3):1104-7.
5. Yao Q, Zhou QH, Shen QL, Qiao ZW, Wang XC, Hu XH. Imaging findings of pulmonary manifestations of chronic granulomatous disease in a large single center from Shanghai, China (1999-2018). *Scientific reports*. 2020;10(1):19349.
6. Martire B, Rondelli R, Soresina A, Pignata C, Broccoletti T, Finocchi A, et al. Clinical features, long-term follow-up and outcome of a large cohort of patients with chronic granulomatous disease: an Italian multicenter study. *Clinical immunology*. 2008;126(2):155-64.

7. Mahdavian SA, Mohajerani SA, Rezaei N, Casanova J-L, Mansouri SD, Velayati AA. Pulmonary manifestations of chronic granulomatous disease. *Expert review of clinical immunology*. 2013;9(2):153-60.
8. Karim F, Loeffen J, Bramer W, Westenberg L, Verdijk R, van Hagen M, et al. IgG4-related disease: a systematic review of this unrecognized disease in pediatrics. *Pediatric rheumatology online journal*. 2016;14(1):18.
9. Grewal K, Cohen P, Kwon JS, Kaufman DA. IgG4-related disease presenting as a lung mass and weight loss: Case report and review of the literature. *Respir Med Case Rep*. 2016;17:27-9.
10. Pandita A, Wong J. IgG4-related disease in lung: a diagnostic challenge. *Pathology*. 2020;52(3):390-2.
11. Langan RC, Gill F, Raiji MT, Mullinax JE, Pittaluga S, Pandalai P, et al. Autoimmune pancreatitis in the autoimmune lymphoproliferative syndrome (ALPS): a sheep in wolves' clothing? *Pancreas*. 2013;42(2):363-6.
12. van de Ven A, Seidl M, Drendel V, Schmitt-Graeff A, Voll RE, Rensing-Ehl A, et al. IgG4-related disease in autoimmune lymphoproliferative syndrome. *Clinical immunology (Orlando, Fla)*. 2017;180:97-9.
13. Hafezi N, Zaki-Dizaji M, Nirouei M, Asadi G, Sharifinejad N, Jamee M, et al. Clinical, immunological, and genetic features in 780 patients with autoimmune lymphoproliferative syndrome (ALPS) and ALPS-like diseases: A systematic review. *Pediatric allergy and immunology : official publication of the European Society of Pediatric Allergy and Immunology*. 2021.
14. Szczawinska-Poplonyk A, Wojsyk-Banaszak I, Jonczyk-Potoczna K, Breborowicz A. Pulmonary manifestation of immunoglobulin G4-related disease in a 7-year-old immunodeficient boy with Epstein-Barr virus infection: a case report. *Italian journal of pediatrics*. 2016;42(1):58.
15. Mattoo H, Stone JH, Pillai S. Clonally expanded cytotoxic CD4(+) T cells and the pathogenesis of IgG4-related disease. *Autoimmunity*. 2017;50(1):19-24.

## Tables

Table 1 – Summary of laboratory findings at the last admission		
Parameters (unit)	Results	Normal ranges
WBC × 10 <sup>3</sup> (cell/uL)	15.2	6000-17000
Absolute lymphocytes count, cells /μL	608	3000-9500
Absolute neutrophils count, cells /μL	13680	1500-8500
RBC (×10 <sup>6</sup> /ul)	3.85	4.0-5.2
Hb (gr/dL)	10.4	11.5-15.5
Platelet (×10 <sup>3</sup> /ul)	249	150-450
CD3+ T cells, %, cell/μL	77.4%, 527	1200-2600
CD4+ T cells, %, cell/μL	38.6%, 263	650-1500
CD8+ T cells, %, cell/μL	34.0%, 232	370-1100
CD19 <sup>+</sup> B cells, %, cell/μL	2.0%, 14	270-860
CD20 <sup>+</sup> B cells, %, cell/μL	1.0%, 7	270-860
CD16 <sup>+</sup> NK cells, %	11.6%	5-19
CD56 <sup>+</sup> NK cells, %	14.3%	3-15
CD16 <sup>+</sup> 56 <sup>+</sup> NK cells, %	8.9%	4-17
IgG (mg/dL)	2530	>700
IgM (mg/dL)	178	>80
IgA (mg/dL)	151	>100
IgE (mg/dL)	>400	Up to 68
NBT	0	>90
Diphtheria Ab (IU/mL)	0.2	>0.01
Anti-Tetanus Ab (IU/mL)	0.14	>0.1
PT (sec)	14	9.6-12.2
INR	1.3	0.8-1.15
PTT (sec)	30	Up to 48
BUN (mg/dL)	6.8	7-17
Creatinine (mg/dL)	0.53	0.4-1
Na (meq/L)	133	135-148
K (meq/L)	4.4	5.3-4.1
P (mg/dL)	3.3	3-7
Ca (mg/dL)	8.1	8.6-10.3
ALK P (U/L)	305	180-1200
AST (U/L)	40	<37
ALT (U/L)	38	Up to 41
Uric acid (mg/dL)	2.5	3-6.4
Mg (mg/dL)	2.2	1.5-2.3
LDH Serum (U/L)	445	290-140
Bilirubin T (mg/dL)	1.5	0.1-1.2

Table 1 – Summary of laboratory findings at the last admission		
Parameters (unit)	Results	Normal ranges
Bilirubin D (mg/dL)	0.5	<0.3
CRP (mg/dL)	108	Up to 6
ESR (mg/dL)	112	0-10

Table 2 - The overlap between IELs and IgG4RD

Pt ID	Age, Sex	IEI Type	IgG4RD Evidence	Clinical Manifestations	Organ of IgG4+ cell infiltration	Treatment	Outcome	Reference, Country
P1	26, Male	Autoimmune lymphoproliferative syndrome	IgG4: 6500, IgG4+ plasma cell infiltration, High CD20-CD38++CD27+ plasmablasts	Organomegaly, Multiple masses in the renal cortex, Acute pancreatitis	Pancreas, Lymph node	Rapamycin, Steroids	Alive	Van de ven et al, 2017, Germany
P2	7, Male	Adaptive immune abnormality and EBV infection	High CD138+ plasma cells, IgG4+ plasma cell infiltration, Storiform fibrosis, Obliterative vascular lesions	Chest pain, Fever, Lymphadenopathy, Lung mass	Lung	Antibiotics, Surgical removal of mass	Alive	Szczawinska-Poplonyk et al, 2016, Poland
P3	43, Male	Idiopathic CD4 Lymphocytopenia	Hypocomplementemia, Increased polyclonal IgG and IgG4 subclass, increased kidney volume	Organomegaly, Pancreatic mass, Jaundice, Enlarged salivary gland, Interstitial nephritis, EBV and CMV infection, Interstitial pneumonia, Lung nodules	Kidney	Steroids	Alive	Rapisarda et al, 2015, Italy
P4	65, Female	Autoimmune lymphoproliferative syndrome	Dense lymphocytic infiltrate, IgG4+ plasma cell infiltration	Enlarged salivary gland, Proptosis, Pancreatic lesions	Lacrimal gland, Pancreas	Steroids	Alive	Langan et al, 2013, USA

## Figures

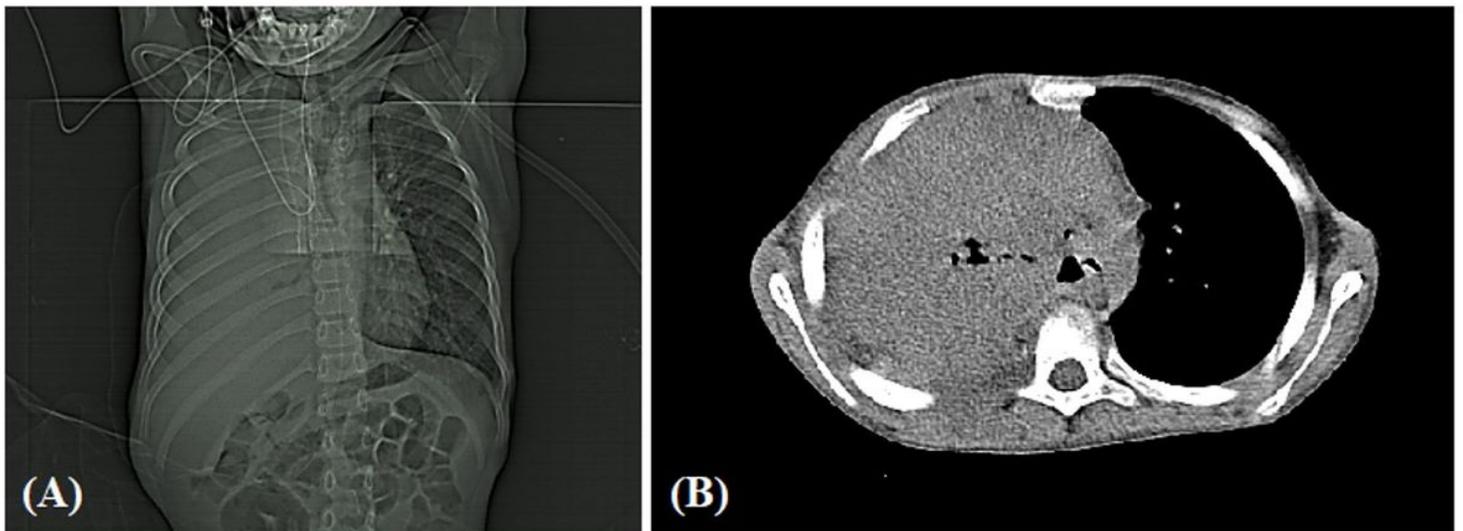

Figure 1

A. Complete opacity in the right lung was detected in chest X-ray. B. The chest spiral CT scan showed a large mass in the right lung, right lung collapse, and mediastinal metastasis.