

Amount of Recurrence Following Surgical Repair of Non-syndromic Craniosynostosis at Single Center

Duygu Baykal

Bursa Uludag University School of Medicine

Rabia Nur Balçın

Bursa Uludag University School of Medicine

M Ozgur Taskapilioglu (✉ ozgurt@uludag.edu.tr)

Bursa Uludag University School of Medicine <https://orcid.org/0000-0001-5472-9065>

Research Article

Keywords: Craniosynostosis, syndromic, Surgical treatment, craniosynostosis, re-synostosis rates, non-syndromic craniosynostosis cases

Posted Date: May 18th, 2021

DOI: <https://doi.org/10.21203/rs.3.rs-503281/v1>

License: © ⓘ This work is licensed under a Creative Commons Attribution 4.0 International License. [Read Full License](#)

Abstract

Background: Craniosynostosis is a deformity of the skull that occurs as a result of early fusion of one or more cranial sutures and can be accompanied by neurological deficits. Craniosynostosis can be classified as syndromic or non-syndromic according to the type of suture involved. Surgical treatment of craniosynostosis in infants basically involves loosening and opening the fused sutures to reduce intracranial pressure, allow the brain to grow, and also fix the skull shape. However, in such cases there is a risk of re-synostosis after surgery. According to the literature, re-synostosis rates vary between 0% and 70%. In this study, we aimed to evaluate the re-operation rate in craniosynostosis cases treated surgically in our clinic.

Methods: A retrospective analysis of 70 non-syndromic craniosynostosis cases treated surgically in the Neurosurgery Department of Bursa Uludag University from 2005–2019 was performed. All patients had undergone total cranial vault remodeling surgically and had been followed up for at least a year.

Results: The study group included 70 patients, comprising 40 (57.1%) male and 30 (42.9%) female patients. The mean age of the group was 10.9 ± 7.8 months (range 3–34 months). Out of 70 patients, repeat surgery due to re-synostosis had been performed once in 5 (7.1%) patients and twice in 1 (1.4%) patient.

Conclusion: Early identification and prompt referral play a very significant role in the management of patients with craniosynostosis. Further studies based on a larger sample size are recommended for more quantitative data and better results.

Introduction

The term craniosynostosis was coined by Otto in 1830, who defined it as the premature fusion of cranial sutures leading to cranial deformity. In 1851, Virchow laid down the general rules for explaining the cranial deformities accompanying craniosynostosis that resulted in interrupted growth and compensatory changes of the skull. Although craniosynostosis is considered to be primarily a developmental defect originating in utero or immediately after birth, several theories have been put forth to explain the etiology of this condition. Advancements in this field have resulted in the identification of genetic mutations related to craniosynostosis syndromes, which has in turn facilitated a better understanding of the mechanisms and factors related to this condition[5].

There exist several classification systems for craniosynostosis. First, depending on the number of sutures undergoing premature fusion, craniosynostosis is termed as simple (a single suture) or complex (two or more sutures). Second, the condition is categorized as primary if it is a case of an isolated craniosynostosis or secondary when it occurs along with comorbidities such as hematological or metabolic disorders, hyperthyroidism, etc. Lastly, the condition is classified as syndromic if it involves multiple organs or non-syndromic if it is an isolated case of craniosynostosis, which is the most common anomaly [9].

Non-syndromic craniosynostosis is observed in 80–85% of the cases. Among the different types of non-syndromic craniosynostosis, the most common is scaphocephaly (fusion of the sagittal suture), which constitutes 40–60% of all cases. The others include trigonocephaly (fusion of the metopic suture), posterior plagiocephaly (fusion of the lambdoid suture), brachycephaly (fusion of the bicoronal suture), and anterior plagiocephaly (fusion of the unicoronal suture) [6]. Syndromic craniosynostosis, like Apert, Crouzon, Muenke, Pfeiffer, Saethre-Chotzen, affects up to 1:30,000 live births with characteristic craniofacial growth restrictions, deformities, and other associated abnormalities. More than 150 syndromes are associated with craniosynostosis.

The fundamental goal of surgical management of craniosynostosis is to loosen the fused sutures for the creation of sufficient space in the cranial vault for the brain to grow, prevent the complications of excessive intracranial pressure, and fix the skull shape. Although there are several surgical approaches such as endoscopic suturectomy, spring-assisted surgery, and total cranial vault remodeling. Total cranial vault remodeling with an optimum surgical duration of 2–12 months, is most commonly used in various centers [8].

The rates of re-operation are not clearly defined in the literature. They have been reported to vary between 0% and 70%. There are frequently noted re-synostosis based on the type of sutures involved. Some authors

state that it is most common in sagittal sutures [4] whereas others maintain that it is least common in these sutures [1]. Hence, we aimed to analyze the re-operation rates in the craniosynostosis cases that were surgically treated in our clinics.

Material And Methods

A retrospective analysis of 70 infants who had been operated upon for non-syndromic craniosynostosis between 2005 and 2019 in the Neurosurgery Department of the Medical Faculty of Bursa Uludag University was conducted. All of them had undergone total cranial vault remodeling surgery and had been followed up for at least a year.

Surgical Procedure

Depending on the closed suture, The patient was operated in the prone or supine position. A bicoronal incision was made through the anterior and posterior fontanelle and the skin flaps were elevated up to the supraorbital rim anteriorly and external occipital tubercle posteriorly. The periosteum was dissected and biparietal craniotomy performed. During this process, extreme caution was exercised to avoid any bleeding. The temporal muscles were peeled up to the squamous part of the bilateral temporal bones. Four bilateral burr-holes were made 2–3 cm lateral to the midline. Depending on the severity of the scaphocephaly, sagittal suture excision was performed, and the skull was re-shaped with “ π ” osteotomies. The sagittal suture was cut at its edges in the form of a bar and separated from the dural sinuses. Barrel stave osteotomies were performed on the frontal and occipital bones at equal intervals to increase the intertemporal width and broaden the occipital region. A “ π ” shape was created after removing 2 additional bone bars from the bilateral temporal bones. A curvilinear bone incision extending inferiorly and superiorly from the anterior leg of the “ π ” was made to increase the biparietal diameter and loosen the temporal bone. The resulting bone flaps were stretched outwardly. A silicon drain was placed in the surgical area to provide drainage to the entire epidural space. The bone flaps were fixed to the sagittal suture with several 2 – 0 non-absorbable sutures, and the wound was closed in layers.

Results

The 70 craniosynostosis cases comprised 32 (45.7%) scaphocephaly, 24 (34.3%) trigonocephaly, 6 (8.6%) plagiocephaly, 5 (7.1%) brachycephaly, and 3 (4.3%) pansynostosis cases.

There was a male predominance among the patients who underwent surgery, as there were 40 (57.1%) males and 30 (42.9%) females. The mean age of the entire study group was 10.9 ± 7.8 months (range 3–34 months). The mean values of the various parameters related to the surgery are as follows: surgical duration was 108 ± 37 min (range 60–225 min), estimated blood loss was 66.7 ± 37.2 cc (range 10–150 cc), intraoperative blood transfusion requirement was 72.5 ± 48.3 cc (range 0–220 cc), and length of stay in the hospital was 2.6 ± 2.2 days (range 0–12 days) (Table 1).

Table 1
All operated non-syndromic craniosynostosis cases at our center

Type of Craniosynostosis	No. (%)	Sex	Age(M)	Time of Operation(min)	Amount of Bleeding(cc)	Amount of Transfusion (cc)	Time of Hospitalization(d)
Scaphocephaly	32(%45,7)	19 M, 13F	10,4 ± 6,9 (3–31)	107,6 ± 36,4 (60–225)	66,6 ± 37,2 (10–150)	72,5 ± 48,3 (0–220)	2,6 ± 2,2 (1–12)
Trigonocephaly	24(%34,3)	15 M 9 F	9,4 ± 4,6 (4–22)	127,1 ± 29,1 (75–180)	100,4 ± 56,3 (30–300)	105 ± 71,9 (30–400)	2,4 ± 1,1 (1–5)
Plagiocephaly	6(%8,6)	3 M 3 F	16,6 ± 15,1 (6–34)	125 ± 39 (75–180)	59,1 ± 32,3 (10–100)	56,6 ± 34,4 (0–90)	2,6 ± 1,7 (1–6)
Brachycephaly	5(%7,1)	2 M 3 F	8,5 ± 6 (3–17)	123,7 ± 41,5 (90–180)	58,7 ± 42,8 (20–120)	58,7 ± 42,8 (20–120)	2 ± 0,8 (1–3)
Pansynostosis	3(%4,3)	1 M 2 F	9 ± 3 (6–12)	160 ± 105,3 (60–270)	116,6 ± 66,5 (60–190)	116,6 ± 73,7 (30–200)	3 ± 0 (3)
M: months, min: minutes, cc: cubic centimeter, d: day							

Out of the 70 patients, 5 (7.1%) of them (4 had scaphocephaly and 1 had brachycephaly) underwent repeat surgery only once and 1 (1.4%) patient (had scaphocephaly) underwent the procedure twice due to re-synostosis (Fig. 1) (Table 2). The time interval between the surgeries of the patients was 13.3 ± 6.6 months – the patient who underwent repeat surgery twice due to re-synostosis had the first one 6 months after the initial surgery and the second one 12 months later. Among the infants who underwent repeat surgery, the mean surgical duration, estimated blood loss, intraoperative blood transfusion requirement, and length of stay in the hospital was 100.8 ± 9.7 min (range 90–115 min), 50.0 ± 36.3 cc (10–110 cc), 55.0 ± 46.3 cc (0–130 cc), 3.8 ± 0.7 days (range 3–5 days), respectively. No intraoperative or postoperative complications or mortality were recorded in any of the cases.

Table 2
All operated resynostosis cases at our center.

No	Type of Craniosynostosis	Time of Recurrence(M)	Time of Operation(Min)	Amount of Bleeding(Cc)	Amount of Transfusion (Cc)	Time of Hospitalization(D)
1	Brachycephaly	12	115	110	130	5
2	Scaphocephaly	18	100	10	0	4
3	Scaphocephaly	9	90	20	20	3
4	Scaphocephaly	24	105	70	60	3
5	Scaphocephaly	12	90	50	80	4
6	Scaphocephaly	7	105	40	40	4
7(2)	Scaphocephaly	12	90	90	100	4
7(2): second operation of #6						

Discussion

Craniosynostosis not only results in cosmetic deformities but also impacts the growth and development of the child, including speech, behavior, and psychology. The re-operation rates mentioned in the literature vary. Wall et al reported the re-operation rates for single suture synostosis cases to be 5.2% (5 out of 97) [12]. McCarthy et al reported this rate in non-syndromic patients as 13.5% (14 out of 104) [7]. In our study, among the 70 patient who had been operated upon, 6 (8.5%) underwent repeat surgery due to re-synostosis. Therefore, the operation rates due to re-synostosis in non-syndromic patients in this study are comparable with the rates mentioned in the literature.

Several studies till date have focused on specific types of craniosynostosis, and the rates of re-operation mentioned in the literature greatly vary. Wagner et al, who studied non-syndromic bicoronal synostosis cases, reported that 36% of them needed re-operation [11]. Another study focusing on isolated sagittal synostosis reported the re-operation rate to be as high as 70.9% [2]. In our case, it was 20% and 12.5% for bicoronal and sagittal synostosis, respectively. This huge difference in the re-synostosis rates between other studies and ours could be attributed to the fact that we included only patients who underwent repeat surgery in our study and excluded re-synostosis cases that did not require surgery.

The re-synostosis rates have been reported to be higher in syndromic patients compared to non-syndromic patients, in the literature [4]. Foster et al reported in their study that multiple-suture synostosis was noted in 50% of the cases with total re-synostosis of which, 37.5% had sagittal suture synostosis. Proven syndromic cases were excluded from our study; however, multiple-suture synostosis was noted in 2 cases. No evidence of syndromic craniosynostosis was found on genetic analysis and physical examination of these patients and also no re-synostosis was detected.

An increase in the intracranial pressure before the first operation in about 50% of the patients with re-synostosis has been reported in earlier studies [3, 10]. It was suggested that intracranial pressure measurement in craniosynostosis may be helpful, which cannot be determined clearly because of wide variations of the disease [4]. In our study, no intracranial pressure measurement of re-synostosis cases was performed. Diagnosis and treatment were based on the computed tomography scan results and clinical condition of the patients.

Wall et al reported higher re-operation rates in infants who underwent primary surgery before 6 months of age than those who underwent surgery later [12]. However, several studies in the literature could not find any correlation between re-operation rate and the age at which the patient underwent surgery [4, 13]. In our study, the mean age of the patients who underwent their first surgery due to craniosynostosis was 10.9 ± 7.8 months. No correlation between the age at first operation and re-operation was found in this study. However, while determining the appropriate time for the first surgery, it must be kept in mind that craniosynostosis is a progressive deformity of the skull base which may be difficult to fix later.

As various studies in the literature have used numerous surgical techniques and reported a wide variation in the re-operation rate, it is difficult to form a correlation between the type of primary surgery and re-operation [4]. Foster et al reported no difference in the mean increase in head circumference between the groups with and without re-synostosis. Additionally, they demonstrated that enlargement of the skull following the first operation was not related to re-operation [4]. In our study, with the exception of 2 cases with pansynostosis, the head circumference correlated with the age. During the follow-up after surgery, re-synostosis was detected due to cosmetic deformity.

One of the main limitations of this study was the small population size. Cases with early onset were operated earlier while late-onset and mild cases underwent surgery at an older age. All the patients were operated by the same surgeon. Therefore, if there was a technical insufficiency, it might have affected the results.

Early detection and intervention followed by developmental monitoring are vital for improving the chances of infants with craniosynostosis and reducing its associated risks, including developmental delay. A multispecialty-team approach involving Orthopedics, Pediatrics, Neurosurgery, and Plastic Surgery should be considered for better management of such patients.

Declarations

Conflict of Interest: The authors declare that they have no conflict of interest.

Funding No funding

Ethics approval This study was approved by the ethical committee of Medipol University (05.05.2020/354)

Consent to participate All authors agree to participate to the study

Consent for publication The authors agree for publication

Availability of data and material Not applicable

Code availability Not applicable

Authors' contributions All authors contributed to the study conception and design. Material preparation, data collection and analysis were performed by Duygu Baykal and Rabia Nur Balçın. The first draft of the manuscript was written by Duygu Baykal and Mevlüt Özgür Taşkapılıoğlu. All authors commented on previous versions of the manuscript. All authors read and approved the final manuscript.

References

1. Adamo MA, Pollack IF (2010) A single-center experience with symptomatic postoperative calvarial growth restriction after extended strip craniectomy for sagittal craniosynostosis. *J Neurosurgery Pediatr* 5(1):131–135. <http://doi.org/10.3171/2009.8.PEDS09227>
2. Agrawal D, Steinbok P, Cochrane D: Recurrence of synostosis following surgery for isolated sagittal craniosynostosis. Paper presented at 40th Meeting of the Canadian Congress of Neurological Sciences. June 14–18, 2005; Ottawa
3. Connolly JP, Gruss J, Seto ML, Whelan MF, Ellenbogen R, Weiss A, Buchman SR, Cunningham ML (2004) Progressive postnatal craniosynostosis and increased intracranial pressure. *Plast. Reconstr Surg* 113:1313–1323. <http://doi.org/10.1097//01.PRS.0000111593.96440.30>
4. Foster KA, Frim DM, Mc Kinnon M (2008) Recurrence of synostosis following surgical repair of craniosynostosis. *Plast Reconstr Surg* 121:70–76. <http://doi.org/10.1097//01.prs.0000299393.36063.de>
5. Garza RM, Khosla RK (2012) Nonsyndromic Craniosynostosis. *Semin Plast Surg* 26(2):53–63. <http://doi.org/10.1055/s-0032-1320063>
6. Kabbani H, Raghuveer TS (2004) Craniosynostosis *Am Fam Physician* 69(12):2863–2870

7. McCarthy JG, Glasberg SB, Cutting CB, Ebstein FJ, Grayson BH, Ruff G, Thorne CH, Wisoff J, Zide DM (1995) Twenty-year experience with early surgery for craniosynostosis: II. The craniofacial synostosis syndromes and pansynostosis— results and unsolved problems. *Plast Reconstr Surg* 96(2):284–295. <http://doi.org/10.1097/00006534-19950800-00006>
8. Okada H, Gosain AK (2012) Current approaches to management of nonsyndromic craniosynostosis. *Curr Opin Otolaryngol Head Neck Surg* 20(4):310–317. <http://doi.org/10.1097/moo.0b013e328355a869>
9. Ursitti F, Fadda T, Papetti L, Pagnoni M, Nicita F, Lannetti G, Spalice A (2011) Evaluation and management of nonsyndromic craniosynostosis. *Acta Paediatr* 100(9):1185–1194. <http://doi.org/10.1111/j.1651-2227.2011.02299.x>
10. Tamburrini G, Caldarelli M, Massimi L, Santini P, Rocco CD (2005) Intracranial pressure monitoring in children with single suture and complex craniosynostosis: A review. *Childs Nerv Syst* 21:913–921. <http://doi.org/10.1007/s00381-004-1117-x>
11. Wagner JD, Cohen SR, Maher H, Dauser RC, Newman MH (1995) Critical analysis of results of craniofacial surgery for nonsyndromic bicoronal synostosis. *J CraniofacSurg* 6:32–37. <http://doi.org/10.1097/00001665-199501000-00010>
12. Wall SA, Goldin JH, Hockley AD, Wake MJC, Poole MD, Briggs M (1994) Fronto-orbital re-operation in craniosynostosis. *Br J Plast Sur* 47(3):180–184. [http://doi.org/10.1016/0007-1226\(94\)90051-5](http://doi.org/10.1016/0007-1226(94)90051-5)
13. Williams JK, Cohen SR, Burstein FD, Hudgins R, Boydston W, Simms C (1997) A longitudinal, statistical study of reoperation rates in craniosynostosis. *Plast Reconstr Surg* 100(2):305–310. [http://doi.org/10.1016/s0278-2391\(98\)20125-2](http://doi.org/10.1016/s0278-2391(98)20125-2)

Figures

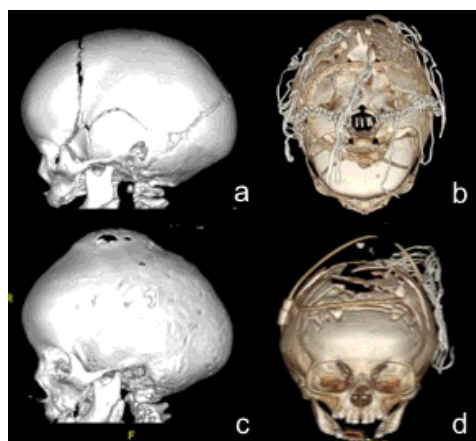

Figure 1

Legend: Case 6: 6 months old scaphocephaly patient. a: Image of first preoperative 3D CT, b: Image of first postoperative 3D CT, c: Image of second preoperative 3D CT, d: Image of second postoperative 3D CT.