

Efficacy of closed reduction for developmental dysplasia of the hip: midterm outcomes and risk factors associated with treatment failure and avascular necrosis

Ge Zhang

Chongqing Medical University Affiliated Children's Hospital <https://orcid.org/0000-0001-6174-5274>

Ming Li

Chongqing Medical University Affiliated Children's Hospital

Xiangyang Qu

Chongqing Medical University Affiliated Children's Hospital

Yujiang Cao

Chongqing Medical University Affiliated Children's Hospital

Xing Liu

Chongqing Medical University Affiliated Children's Hospital

Cong Luo

Chongqing Medical University Affiliated Children's Hospital

Yuan Zhang (✉ yuanz2008@126.com)

<https://orcid.org/0000-0002-4839-0218>

Research article

Keywords: Developmental dysplasia of the hip, closed reduction, avascular necrosis of femoral head.

Posted Date: November 2nd, 2020

DOI: <https://doi.org/10.21203/rs.3.rs-38289/v3>

License:  This work is licensed under a Creative Commons Attribution 4.0 International License.

[Read Full License](#)

Version of Record: A version of this preprint was published on December 2nd, 2020. See the published version at <https://doi.org/10.1186/s13018-020-02098-3>.

Abstract

Background: The purpose of this study was to evaluate the efficacy after closed reduction (CR) in the treatment of developmental dysplasia of the hip (DDH) and to investigate risk factors associated with CR failure and avascular necrosis (AVN) occurrence in follow-ups.

Methods: The study retrospectively included 110 patients and 138 hips with DDH diagnosis that underwent closed reduction between February 2012 and November 2015 in our single tertiary medical institution. The failure rate of CR and the underlying risk factors were evaluated. Meanwhile, the incidence of AVN and the related risk factors among the successful CR cases were assessed.

Results: The overall failure rate of DDH treated by CR in present study was 31.16% (43/138). Risk factors for the CR failure was older age at the time of CR (≥ 18.35 month), large medical interval before CR (≥ 35.35 millimeters), and severer dislocation of the affected hip (IDHI grade III and IV). The incidence of AVN was 8.33% (6/72) in the patients with successful CR at last follow-up. No significant risk factors had been established in present study that associated with the AVN occurrence.

Conclusions: For the treatment of DDH with CR, patients with younger age might achieve better outcomes, early diagnosis and early treatment might be the key point in the DDH treatment.

Background

Developmental dysplasia of the hip (DDH) is a common hip deformity among infants which affects 1% to 3% of newborns ^[1]. The literatures suggested that the pathogenesis of DDH might be related to genetic abnormalities ^{[2][3]}. The DDH encompasses a spectrum of disorders according to the relationship between acetabulum and femoral head which are ranged from mild acetabular dysplasia to hip subluxation and eventually dislocation. It has been reported that DDH is the most common cause of hip arthritis in women younger than 40 years and accounts for 5% to 10% of all total hip replacements in the United States ^[4]. Different treatment modalities for DDH have been well established and appropriate procedures should be applied depends on the patient's age and the severity of the disorder ^[5]. In any circumstances, the primary goal of treatment is to achieve a stable, concentric reduction to enable normal femoral head development and continued acetabular growth and remodeling ^[6]. Early diagnosis and treatment for the DDH are essential to avoid further surgical interventions in some cases. A successful initial treatment of DDH with the Pavlik harness appears to restore the natural development of the hip to normal ^[7]. Unfortunately, many patients, especially those in developing countries, miss this early treatment window ^[8].

Closed reduction (CR) followed by 3-4 months immobilization in spica casting is considered the standard method for children presenting at 6-18 months of age, whereas the success rates varied in the literature, and domiciliary traction can also achieve better results ^[9]. In order to improve the success of CR for the treatment of DDH, it is necessary to identify true predictors of failure ^[10]. In addition, the avascular necrosis (AVN) of the femoral head is the most feared and frequent complication after CR procedure. The

probable etiologies and the risk factors associated to the AVN has been widely discussed but controversies still remained, which indicating a need for more rigorous identification of AVN risk factors for prognostic and preventive purposes.

Therefore, this study aims to evaluate the efficacy of CR in treating patients with DDH, and to determine the risk factors for CR failure and investigate AVN occurrence among patients after preliminary successful CR.

Methods

2.1 Patients selection

This study is a retrospective observational cohort study. After approval from the institutional review board of Children's Hospital of Chongqing Medical University (No.2017001). We retrospective screened patients who underwent CR due to DDH between February 2012 and November 2015 in our single tertiary medical institution. Our inclusion criteria were 1) Patients with late-presenting DDH that more than six months at diagnosis and patients who failed to the prior treatment including Pavlik harness or Ilfeld abduction orthoses; 2) DDH patients with hip subluxation and dislocation (IHDI \geq grade II); 3) patients were received CR following the bilateral long leg hip spica cast immobilization; 4) patients and their radiographic data were followed for at least 24 months. Exclusion criteria were 1) Patients with acetabular dysplasia only or slight subluxation; 2) the hip dislocation was associated with a syndrome or other congenital hip abnormality; 3) patients with history of any open reduction procedure before initial CR; 5) patients with incomplete clinical and radiographic data at presentation.

After screened, one hundred and ten DDH patients with 138 affected hips were included in present study. There were 17 males and 93 females. There were 82 patients with unilateral DDH (82 hips) and 28 patients with bilateral DDH (56 hips). The average age at the initial treatment was 16.57 ± 4.96 months which was range from 6.40 to 33.20 months.

2.2 Closed reduction procedure

Arthrography was performed in all the affected hips of included patients through an adductor longus muscle approach using 1 cm³ of Iohexol as a contrast to evaluate hip position and assist reduction [11]. The reduction was performed by Ortolani manoeuvre gently, and CR was considered to be achieved when the centre of the femoral head had been pulled down to a position opposite the triradiate cartilage (**Figure 1**). Furthermore, if the adductor contracture impeding the hip reduction, the percutaneous adductor tenotomy was performed to reach a reliable safe zone [12]. Thereafter, as concentric and stable reduction was achieved, the hip was immobilized by the bilateral long leg hip spica cast at 90° to 110° of flexion and 40° to 60° of abduction for 12 weeks, with a plaster change at six weeks. All patients were treated with an abduction orthoses after removal of the spica cast for a period of more than three months until concentric reduction was stable. During follow-ups, affected hips with redislocation and/or the residual acetabular dysplasia would be suggested to CR failure, and the open procedures (open reduction of the

dislocated hip concomitant with innominate osteotomy and/or femoral osteotomy) would be conducted only if informed consents were obtained from these patients' parents. All patients were followed-up every three months in the first year after removal of cast, and then followed up every six months during the second year, and every year thereafter. Anteroposterior pelvic radiographs and the frog leg lateral view were performed in all patients preoperatively and at each follow-up after removal of spica cast to assess the reduction. Nevertheless, patients were only taken an anteroposterior pelvic radiograph during Spica casting immobilization. However, for a hip with an uncertain reduction, a CT scan or MRI would be further employed for intensive evaluation. All the enrolled patients' radiographs were reviewed individually by two researchers (Y. Z. and G. Z.) and all the classifications were determined by two authors with a consensus.

2.3 Radiographic evaluation before initial closed reduction

2.3.1 IHDI (International Hip Dysplasia Institute classification): The degree of the hip dislocation was assessed on the basis of the IHDH classification^[13].

2.3.2 Presence of ossific nucleus of femoral head: The presence of a proximal femoral ossific nucleus in each patient was reviewed and recorded based on the pelvic plain radiographs before the initial CR.

2.3.3 AI measurements: The acetabular index was measured on the AP pelvic radiographs to evaluate the acetabulum developmental situation at the time of CR^[14].

2.3.4 Medial interval (MI) after CR: the medial interval was defined as the vertical distance between the medial edge of the ischium to the middle point of the proximal metaphyseal border of the femur^[15].

2.3.5 Osteonecrosis of femoral head: The definition of femoral head osteonecrosis was graded according to the Bucholz-Ogden system^[16]. As the Bucholz-Ogden type I and II is not currently thought to affect the functional and radiographic outcomes at skeletal maturity^[17]. We therefore defined that type III and IV as the femoral head osteonecrosis in present study.

2.3.6 Severin Classification: The radiographic outcomes were assessed on the basis of the Severin radiographic classification^[18]. Severin types I and II were considered to a success of CR, however, the types III, IV, V, and VI were considered to a failure of CR.

2.4 Primary outcomes

Our primary outcome was to evaluate the efficacy of CR in the treatment of DDH and to further investigate the underlying risk factors associated to the CR failure. Failure of CR was defined as follow: 1) a hip that underwent the OR procedures (open reduction of the hip with/without osteotomies) owing to the redislocation or persistent acetabular dysplasia after initial CR; 2) a hip with a grade range from III to VI according to the Severin radiographic classification at the latest follow-up. For the determination of the risk factors related to the CR failure, it is logical to adopt cases instead of hips as the independent

variable because the demographic data (age, sex, etc.) was unique in each case with bilateral DDH. Therefore, cases would be defined as failure even if only single side failure occurred in the bilateral DDH.

2.5 Secondary outcomes

As osteonecrosis of femoral head after CR in the treatment of DDH was also a widely concerned issue. Therefore, we further assessed the AVN occurrence among the cases with preliminary successful CR.

2.6 Statistic analysis

All variables were analyzed by SPSS 22.0. Statistical software, and continuous data were indicated by $X \pm SD$. Chi-square test and ANOVA analysis was used for univariate comparison and binary logistic regression analysis was used for multivariate analysis, respectively. When investigate the relevant risk factors, the ROC curve was used to determine the grouping node, and the $AUC > 0.5$ was considered the model have predictive value. Determined the level of statistical significance with the P value set at 0.05 ($P \leq 0.05$).

Results

After screened, there were 110 patients with 138 hips included in present study. Patient demographics and radiographic findings are shown in **Table 1**.

Table 1 Patient demographics of 110 patients included in the study.

Number of patients / hips (n)	110 patients / 138 hips
Age at initial CR (Mo)	16.57 \pm 4.96 (6.40 to 33.20)
Follow-up (Mo)	51.22 \pm 13.35 (24.03 to 79.37)
AI at the initial CR (°)	36.48 \pm 6.17
MI after CR	36.28 \pm 6.16
Sex (n)	
Male	17 patients
Female	93 patients
Laterality (n)	
Unilateral DDH	82 patients
Bilateral DDH	28 patients
Percutaneous adductor tenotomy (n)	
Yes	64 patients / 85 hips
No	46 patients / 53 hips
Presence of femoral ossific nucleus (n)	
Yes	64 patients / 120 hips
No	15 patents / 18 hips
IHDI grade (n)	
II	29 patients / 37 hips
III	40 patients / 48 hips
IV	41 patients / 53 hips

As described in the methods part, the failure of CR treatment was defined hips which underwent OR procedures following CR treatment or hips with grade Severin III or above at the latest follow-up. There were 27 patients with 32 hips underwent OR following CR treatment owing to the recurrence of dislocation (10 hips) or sustained acetabular dysplasia (22 hips) at any time during follow-ups. Among the patients underwent OR procedures, 19 hips from 19 unilateral DDH patients and 13 hips from 8 bilateral DDH patients. Among bilateral cases, there were 10 hips in 5 bilateral DDH patients underwent bilateral OR and 3 hips in 3 bilateral DDH patients under single side OR. And there were 11 patients with 11 hips were defined as failure because of the unsatisfactory Severin grading (grade III or more), including 10 hips from 10 unilateral DDH patients and one hip from one bilateral patient with single side failure. In conclusion, the overall failure rate of DDH hips treated by CR in present study was 31.16% (43/138).

For the inclusion of the hip radiographic indices of CR failed cases, we included the 82 affected hips of the 82 unilateral DDH cases and 4 affected hips of the four bilateral DDH cases with single side failure occurrence into analysis. Otherwise, we selected the left hips and their radiographic indices into analysis of cases that bilateral success (19 patients) or failure (5 patients) among bilateral DDH cases because of a general preponderance of the left hip is the frequently involvement side in DDH. Ultimately, 110 patients with 110 hips were included for the prognostic factor evaluation in the CR treatment. According to the different endings, there were 72 cases in the successful group and 38 cases in the failed group. In the univariate analysis, the mean age at the CR was significant older in failure group than that in the satisfactory group (15.72 ± 4.74 vs. 18.17 ± 5.04 , $P=0.013$). We constructed a receiver operating characteristic (ROC) curve of the age at CR treatment and demonstrated the optimal cut-off point was 18.35 months (area under the curve [AUC] = 0.655, 95% CI = 0.547 to 0.763, $P=0.008$) (**Figure 2a**). Cases underwent initial CR at lower age (≤ 18.35 month) were significantly more likely to result a satisfactory outcome than those at older age (>18.35 month) ($P<0.001$). The MI after CR immediately was higher in failed group than that in successful group ($P<0.001$). The ROC curve established the cutoff was 35.35mm, and cases with MI less than 35.35mm showed significant higher successful CR rate ($P<0.001$) (**Figure 2b**). Cases that classified with IHD1 grade II were significantly more likely to result a success than those with grade III ($P=0.048$) or grade IV ($P=0.002$), respectively. On the contrary, there was no significant difference between two groups among other prognostic factors (**Table2**). Furthermore, the Binary logistic regression model retained initial age at CR and MI after CR immediately as the significant diagnostic variables (**Table3**).

Table 2 The univariate analysis of the risk factors related to the CR in the treatment of DDH.

	Satisfactory group	Unsatisfactory group	P
Number of patients (n)	72	38	
Age at initial CR (Mo)	15.72 ± 4.74	18.17 ± 5.04	0.013
MI after CR	31.38±4.75	34.69±3.81	<0.001
Age grading at initial CR (n)			0.007
≤ 18.35 months	48	16	
>18.35 months	24	22	
Sex (n)			0.532
Male	10	7	
Female	62	31	
Laterality (n)			0.757
unilateral DDH	53	29	
bilateral DDH	19	9	
MI after CR			<0.001
<35.35mm	57	16	
>35.35mm	15	22	
Seniority of orthopedists (n)			0.137
≤ 15 years	25	8	
> 15 years	47	30	
Presence of femoral ossific nucleus (n)			0.49
Yes	61	34	
No	11	4	
IHDI grade (n)			0.010
II	25	4	
III	26	14	
IV	21	20	
AI at the initial CR (°)	35.92 ± 6.49	37.53 ± 5.45	0.196

Table 3 The Binary logistic regression model of the risk factors related to the CR in the treatment of DDH.

	Regression coefficient	95% CI of coefficient	Odds ratio	P
Intercept (constant)	-1.656			
Age grading at initial CR				
>18.35 months VS. ≤ 18.35 months	0.990	1.124 to 6.447	2.692	0.026
MI after CR				
<35.35mm VS >35.35mm	1.581	2.013 to 11.741	4.862	<0.001

To evaluate the incidence of AVN of femoral head after preliminary success of CR, we excluded the 38 failure cases (29 unilateral cases and 9 bilateral cases) and all of their 47 hips. There were 72 patients with 91 hips enrolled in analysis after excluded the unsatisfactory cases with their accompanied hips. We also adopted cases instead of hips into analysis owing to the characteristics of bilateral cases mentioned above. For the radiographic data extraction, we selected the affected hip in bilateral DDH patients with single side AVN; otherwise we selected the left hip in bilateral DDH patients with two sides AVN or without AVN. The incidence of AVN was 6/72 (8.33%) assessed from the latest radiographs. Thereafter, we assessed the risk factors associated with the development of AVN after preliminary successful CR. The univariate analysis revealed that occurrence of AVN was not affected by any prognostic factors as shown in *Table4*.

Table 4 The univariate analysis of the risk factors related to the incidence of AVN of femoral head after CR.

	non-AVN	AVN	P
Number of patients (n)	66	6	
Age at initial CR (Mo)	15.97 ± 4.67	12.98 ± 45.04	0.141
Sex (n)			1
Male	9	1	
Female	57	5	
Laterality (n)			0.936
Unilateral DDH	48	5	
Bilateral DDH	18	1	
Percutaneous adductor tenotomy (n)			0.308
Yes	24	4	
No	42	2	
Seniority of orthopedists (n)			0.086
≤ 15 years	25	0	
> 15 years	41	6	
Presence of femoral ossific nucleus (n)			1
Yes	10	1	
No	56	5	
IHDI grade (n)			0.703
II	23	2	
III	23	3	
IV	20	1	
MI after CR	31.83±3.40	26.55±4.64	0.008
AI at the initial CR (°)	35.80 ± 6.60	37.33 ± 5.48	0.582

Discussion

The successful rates of CR in the treatment of DDH were inconsistent in the literature which ranged from 43% to 92 %^{[19][20]}. In practical, if concentric, stable reduction of the hip cannot be achieved, An OR procedure is an alternative for DDH. For efficacy evaluation of CR in the treatment of DDH, most studies only defined early CR failure as an endpoint, in which hips did not achieve stable reduction and need to OR^{[17][21][22][23][24]}. However, we believed that hips with unsatisfactory radiographic outcomes such as residual acetabular dysplasia or subluxation in the long-term follow-ups who did not undergo further intervention should be also taken into consideration when determining the failure of CR. To avoid the affected hips which might be progressing into degenerative hip disease, most of these cases should have been received further interventions to improve the congruence between acetabulum and femoral head. However, the fact is that not all these patients got further treatment because of their parents refused owing to the asymptomatic state till the latest follow-up^[25]. Consequently, the diversity failure rates of CR in the treatment DDH might be partially dependent on the different evaluating criteria for failure. It was reported that the unsatisfactory Severin grades after DDH treatment might lead to insufficient containment of acetabulum on femoral head which would be further lead to severe degenerative hip changes^[26]. Altogether, the failures should be comprised of the OR cases following CR at early stage and cases with unsatisfactory Severin grades at last follow-up. In conclusion, the overall failure rate of DDH after CR treatment in present study was 31.16% (43/138). Furthermore, if the prognosis and the related risk factors of failure can be predicted at the time of initial CR, the parents can be informed regarding the outcome and future managements of their children. Many factors have been reported to as the risk factors for the failed CR including an older age, high dislocation grade or large AI and so on^{[10][27]}. It has been documented that age is an important prognostic factor in the treatment of DDH with CR, and a patient over the age of 18 months at the initial CR is likely to be associated with a poor prognosis^{[28][29][30][31]}. Herein, we observed the similar outcomes that patients older than 18.35 months at the age of CR might progress poor outcomes when compared with those younger patients. Altogether, we concluded that using CR as a treatment regime for DDH among patients whose age over than 18 months might not be a reasonable choice.

The failure rate of CR in treating DDH was increased with the severe grading of the dislocation of hips^[32]. The higher dislocation grading correlating with an increased risk of following open reduction procedures^[33]. In present study, our results also showed that the more severe dislocation of the DDH before CR was significantly associated to the inferior outcomes after CR. The successful rate in IHDI grade II was significantly higher than that in grade III (P=0.048) or grade IV (P=0.002), respectively. Although there is no difference in successful rate between grade III and grade IV (P=0.209), whereas the failed incidence in grade III was 35% (14/40) was also lower than that in grade IV 48.79% (20/41). We inferred that more included cases in future research might be demonstrate more predictable outcomes. Theoretically, there are more soft tissues between femoral head and acetabulum in the affected hips with higher IHDI grade, and the pressure between the femoral head and the acetabulum was greater after the closed reduction that would be acted as the obstructs in the “docking” process subsequently result in a failed outcomes including the redislocation, sustained subluxation and/or insufficient acetabular remodeling^[34]. Actually,

in present study, we employed the medial interval (MI) value in attempting to determine the soft tissue obstruction between the acetabulum and femoral head after initial reduction. Our results showed that the satisfactory group demonstrated a less MI than that in unsatisfactory group, and we also constructed that MI more than 35.35mm after CR immediately might be strongly indicated a poor outcomes. In present study, we included patients with treatment history of Pavlik harness or abduction orthoses. Our results showed the orthoses treatment did not affected the CR results. However, this points should be further discussed in further studies, because the failure of orthoses treatment for DDH in infants may involve many variables, especially the compliance to the standard treatment regimen, and these patient-related variables lead to the bias outcomes^[35].

Avascular necrosis (AVN) of femoral head is one of the most concerning complications following CR, which might be result in hip pain, limb-length discrepancy, abnormal gait and premature hip degenerative disease that eventually affected hip functions and needed to further interventions in adulthood^[19]. Previous studies reported a discrepant rates of AVN which were ranged from 0% to 67%^[36]. Earlier studies have reported that various possible factors related to the AVN, including the age at the onset of treatment^[37], genders^[38], the severity of hip dislocation at treatment^[39], laterality (unilateral/bilateral DDH)^[40], absence of proximal femoral ossific nucleus^[41], failed Pavlik harness treatment^[42], or without adductor tenotomy^[43]. However, either of these underlying factors was disputed^{[5][44][45]}. Whilst these variations may be a consequence of natural variation due to the relatively small case numbers, different cases selection or the diversities in therapeutic regimes. In present study, our results showed that the AVN occurs in 6/72 (8.33%) of patients with satisfactory outcomes after CR. Furthermore, the occurrence of AVN was unaffected by gender, laterality, the age at CR, presence of the ossific nucleus, adductor tenotomy, seniority of orthopedists, prereluction AI or severity of dislocation. These results were similar to the results from a recent prospective, multicenter research^[45]. As AVN after CR was a multifactorial event, the high quality, prospective studies with large samples is still need to elucidate the precise risk factors associated to the AVN after DDH treatment.

Conclusion

In general, the CR is still an effective procedure for the treatment of infant and toddler patients with DDH. For DDH patients with older age and severer dislocation, it is important to keep a close watch after CR and take appropriate intervention to avoid progressive dysfunction of the hip. No determined factors had been confirmed associating with the AVN occurrence after preliminary CR success in present study.

However, there are still some limitations in present study. The AVN evaluation after CR should be included more cases and longer follow-up as osteonecrosis secondary to the treatment of DDH is a relatively benign condition in children and teenagers. Errors might be introduced when radiographic induces measurements such as AI or MI, either by incorrectly positioning of child for radiographs (hip flexion/extension and rotation) or by inter- or intra- observer errors.

Abbreviations

DDH: Developmental Dislocation of the Hip, CR: Closed Reduction, OR: Open Reduction, AI: Acetabular Index, AVN: Avascular necrosis, IHDI: International Hip Dysplasia Institute classification, RAD: the residual acetabular dysplasia, AP: Anteroposterior. MI: Medial interval.

Declarations

Ethics approval and consent to participate

The study was institutional review board approval by Children's Hospital of Chongqing Medical University (No.2017001).

Consent for publication:

Not applicable

Availability of data and materials:

The datasets used and/or analysed during the current study are available from the corresponding author on reasonable request.

Competing interests:

The authors declare that they have no competing interests.

Funding:

This research received no specific grant from any funding agency in the public, commercial or not-for-profit sectors.

Authors' contributions:

YZ, ML and GZ were involved in the conception and design of the project. All authors participated the surgery implementation. YZ and GZ collected and extracted the data. YZ and GZ conducted the analysis and data interpretation. YZ drafted the manuscript. YZ and ML made the critical revisions. All authors read, provided feedback and approved the final manuscript.

References

1. Sewell MD, Rosendahl K, Eastwood DM. Developmental dysplasia of the hip. *BMJ: British Medical Journal (Overseas & Retired Doctors Edition)* 2009;339(7732):1242-1248.
2. Kapoor B, Dunlop C, Wynn-Jones, et al. Vitamin D and oestrogen receptor polymorphisms in developmental dysplasia of the hip and primary protrusio acetabuli—a preliminary study. *Journal of*

- negative results in biomedicine 2007 Jun 28;6:7.
3. Ghosh S, Fryer AA, Hoban PR, et al. Fibrillin 1 gene with R2726W mutation is absent in patients with primary protrusio acetabuli and developmental dysplasia of the hip. *Med Sci Monit.* 2009 May;15(5):CR199-202.
 4. Shaw BA, Segal LS. Evaluation and Referral for Developmental Dysplasia of the Hip in Infants. *PEDIATRICS* 2016;138(6): e20163107-e20163107.
 5. Cooper AP, Doddabasappa SN, Mulpuri K. Evidence-based Management of Developmental Dysplasia of the Hip. *Orthopedic Clinics of North America* 2014;45(3):341-354.
 6. Yang S, Zusman N, Lieberman E, et al. Developmental Dysplasia of the Hip. *Pediatrics* 2019;143(1):e20181147.
 7. Swarup I, Penny CL, Dodwell ER. Developmental dysplasia of the hip: an update on diagnosis and management from birth to 6 months. *Current Opinion in Pediatrics* 2018;30:84-92.
 8. Murgai RR, Harris LR, Choi PD, et al. Socioeconomic risk factors for poor outcomes of developmental dysplasia of the hip. *J Pediatr* 2019;211:159-163.
 9. Capasso G, Maffulli N. Domiciliary management of congenital dislocation of the hip. *Bull Hosp Jt Dis Orthop Inst.* 1990 Spring;50(1):77-83.
 10. Sucato Daniel J, De La Rocha Adriana, Lau Karlee, Ramo Brandon A. Overhead Bryant's Traction Does Not Improve the Success of Closed Reduction or Limit AVN in Developmental Dysplasia of the Hip. *J Pediatr Orthop*, 2017: 37(2), e108-e113.
 11. Li Y, Guo Y, Li M, et al. Multi-center Pediatric Orthopedic Study Group of China. Acetabular index is the best predictor of late residual acetabular dysplasia after closed reduction in developmental dysplasia of the hip. *Int Orthop* 2018;42:631-640.
 12. Ramsey PL, Lasser S, MacEwen GD. Congenital dislocation of the hip. use of the Pavlik harness in the child during the first six months of life. *J Bone Joint Surg Am* 1976;58:1000-1004.
 13. Narayanan U, Mulpuri K, Sankar WN, et al. reliability of a new radiographic classification for developmental dysplasia of the hip. *J PediatrOrthop* 2015;35(5):478-484.
 14. Albinana J, Dolan L A, Spratt K F, Morcuende J, Meyer M D, Weinstein S L. Acetabular dysplasia after treatment for developmental dysplasia of the hip. Implications for secondary procedures. *J Bone Joint Surg Br*, 2004: 86(6), 876-86.
 15. Ohmori Takao, Endo Hirotsuke, Mitani Shigeru, Minagawa Hiroshi, Tetsunaga Tomonori, Ozaki Toshifumi. Radiographic prediction of the results of long-term treatment with the Pavlik harness for developmental dislocation of the hip. *Acta Med. Okayama*, 2009: 63(3), 123-8.
 16. Reimers J. The stability of the hip in children: A radiological study of the results of muscle surgery in cerebral palsy. *Acta OrthopScand Suppl* 1980;51(S184):1-100.
 17. Roposch A, Liu LQ, Offiah AC, et al. Functional outcomes in children with osteonecrosis secondary to treatment of developmental dysplasia of the hip. *J Bone Joint Surg Am* 2011;93(24):e145.

18. Carroll KL, Murray KA, MacLeod LM, et al. Measurement of the center edge angle and determination of the Severin classification using digital radiography, computer-assisted measurement tools, and a Severin algorithm: intraobserver and interobserver reliability revisited. *J PediatrOrthop* 2011;31(4):e30-35.
19. Cha SM, Shin HD. Long-term results of closed reduction for developmental dislocation of the hip in children of walking age under eighteen months old. *Int Orthop* 2018;42:175-182.
20. Yamada N, Maeda S, Fujii G, et al. Closed reduction of developmental dislocation of the hip by prolonged traction. *J Bone Joint Surg Br* 2003;85:1173-1177.
21. Tang Hao-Che, Lee Wei-Chun, Kao Hsuan-Kai et al. Surgical Outcomes of Developmental Dysplasia of the Hip With or Without Prior Failed Closed Reduction. *J Pediatr Orthop*, 2015, 35: 703-7.
22. Tennant S J, Eastwood D M, Calder P et al. A protocol for the use of closed reduction in children with developmental dysplasia of the hip incorporating open psoas and adductor releases and a short-leg cast: Mid-term outcomes in 113 hips. *Bone Joint J*, 2016, null: 1548-1553.
23. Tennant Sally J, Hashemi-Nejad Aresh, Calder Peter et al. Bilateral Developmental Dysplasia of the Hip: Does Closed Reduction Have a Role in Management? Outcome of Closed and Open Reduction in 92 Hips. *J Pediatr Orthop*, 2019, 39: e264-e271.
24. Walter Sebastian Gottfried, Endler Christoph Hans-Jürgen, Remig Anna Christina et al. Risk factors for failed closed reduction in dislocated developmental dysplastic hips. *Int Orthop*, 2020, 10.1007/s00264-020-04655-1.
25. Kim HT, Kim JI. Acetabular development after closed reduction of developmental dislocation of the hip. *J PediatrOrthop* 2000;20:701-708.
26. Malvitz TA, Weinstein SL. Closed reduction for congenital dysplasia of the hip. Functional and radiographic results after an average of thirty years. *J Bone Joint Surg Am* 1994;76:1777-1792.
27. Kitoh H, Kitakoji T, Katoh M. Prediction of acetabular development after closed reduction by overhead traction in developmental dysplasia of the hip. *J Orthop Sci* 2006;11:473-477.
28. Perajit E, Tanatip S, Thunchanok J, et al. The Factor Causing Poor Results in Late Developmental Dysplasia of the Hip (DDH). *J Med Assoc Thai* 2015;8(19):32-37.
29. Terjesen T, Horn J, Gunderson RB. Fifty-year follow-up of late-detected hip dislocation: clinical and radiographic outcomes for seventy-one patients treated with traction to obtain gradual closed reduction. *J Bone Joint Surg Am* 2014;96:e28.
30. Barakat AS, Zein AB, Arafa AS, et al. Closed reduction with or without adductor tenotomy for developmental dysplasia of the hip presenting at walking age. *Current Orthopaedic Practice*, 2017; 28(2):195-199.
31. Bolland BJ, Wahed A, Al-Hallao S, et al. Late reduction in congenital dislocation of the hip and the need for secondary surgery: radiologic predictors and confounding variables. *J PediatrOrthop* 2010;30: 676-682.
32. Tennant SJ, Hashemi-Nejad A, Calder P, et al. Bilateral developmental dysplasia of the hip: does closed reduction have a role in management? outcome of closed and open reduction in 92 hips. *J*

- PediatrOrthop 2019;39:e264-e271.
33. Ramo BA, De La Rocha A, Sucato DJ, et al. A new radiographic classification system for developmental hip dysplasia is reliable and predictive of successful closed reduction and late pelvic osteotomy. *J PediatrOrthop* 2016; 38:16-21.
 34. Talathi NS, Chauvin NA, Sankar WN. Docking of the femoral head following closed reduction for DDH: does it really occur? *J PediatrOrthop* 2018;38:e440-e445.
 35. Ömeroglu. Treatment of developmental dysplasia of the hip with the Pavlik harness in children under six months of age: indications, results and failures. *Journal of children's orthopaedics*,2018;12(4):308-316.
 36. Chen C, Doyle S, Green D, et al. Presence of the ossific nucleus and risk of osteonecrosis in the treatment of developmental dysplasia of the hip: a meta-analysis of cohort and case-control studies. *J Bone Joint Surg Am* 2017;99:760-767.
 37. Kruczynski J. Avascular necrosis of the proximal femur in developmental dislocation of the hip. Incidence, risk factors, sequelae and MR imaging for diagnosis and prognosis. *Acta OrthopScand Suppl* 1996;268:1-48.
 38. Schur MD, Lee C, Arkader A, et al. Risk factors for avascular necrosis after closed reduction for developmental dysplasia of the hip. *J Child Orthop* 2016;10:185-192.
 39. Sibiński M, Marek S, Marcin D, et al. Risk factors for avascular necrosis after closed hip reduction in developmental dysplasia of the hip. *OrtopediaTraumatologiaRehabilitacja* 2004; 6(1):60-66.
 40. Morbi AH, Carsi B, Gorianinov V, Clarke NM. Adverse Outcomes in Infantile Bilateral Developmental Dysplasia of the Hip. *J PediatrOrthop* 2015;35:490-495.
 41. Segal LS, Boal DK, Borthwick L, et al. Avascular necrosis after treatment of DDH: the protective influence of the ossific nucleus. *J PediatrOrthop* 1999;19:177-184.
 42. Tiruveedhula M, Reading IC, Clarke NM. Failed Pavlik harness treatment for DDH as a risk factor for avascular necrosis. *J PediatrOrthop* 2015;35:140-143.
 43. Carney BT, Clark D, Minter CL. Is the absence of the ossific nucleus prognostic for avascular necrosis after closed reduction of developmental dysplasia of the hip? *J Surg Orthop Adv* 2004;13(1):24-29.
 44. Gornitzky Alex L, Georgiadis Andrew G, Seeley Mark A et al. Does Perfusion MRI After Closed Reduction of Developmental Dysplasia of the Hip Reduce the Incidence of Avascular Necrosis? *Clin Orthop Relat Res* 2016, 474: 1153-1165
 45. Sankar WN, Gornitzky AL, Clarke NMP, et al. Closed reduction for developmental dysplasia of the hip: early-term results from a prospective, multicenter cohort. *J PediatrOrthop* 2019;39:111-118.

Figures

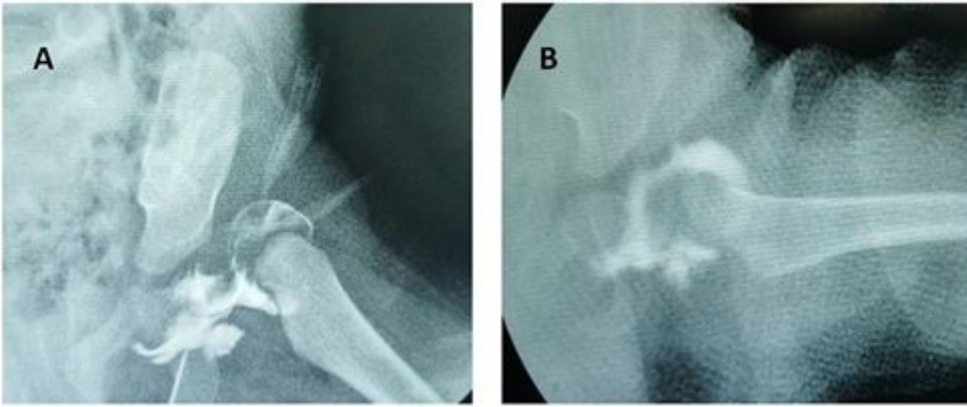

Figure 1

The hip was dislocated from the acetabulum before CR (a); The concentric reduction has been achieved after CR.

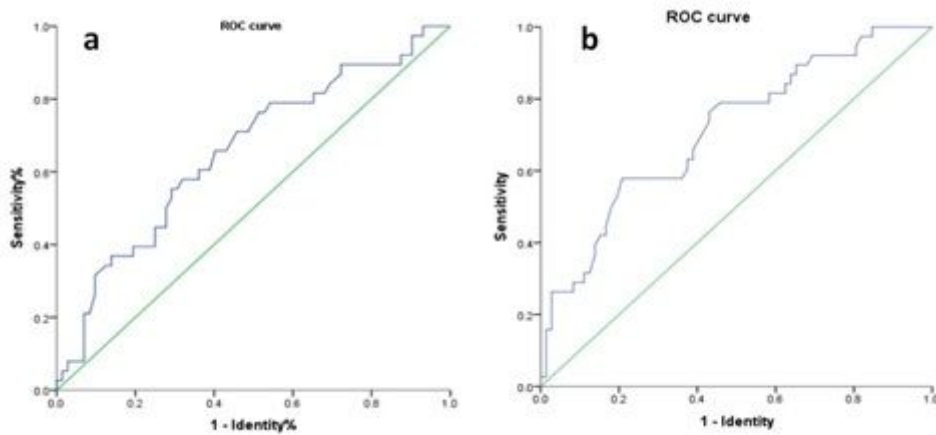

Figure 2

The ROC curve of the age at initial CR (a); The ROC curve of MI after CR immediately (b).