

# Experience of N-acetylcysteine airway management in the successful treatment of one case of critical condition with COVID-19

**Yan Liu**

Hubei University of Medicine

**Guoshi Luo**

Hubei University of Medicine

**Xin Qian**

Hubei University of Medicine

**Chenglin Wu**

Hubei University of Medicine

**Yijun Tang**

Hubei University of Medicine

**kun lu** (✉ [460046505@qq.com](mailto:460046505@qq.com))

Macau University of Science and Technology

**Biyu Chen**

Hubei University of Medicine

**Elaine Lai-Han Leung**

Macau University of Science and Technology

**Meifang Wang**

Hubei University of Medicine

---

## Case report

**Keywords:** New coronavirus pneumonia, hypercapnia, bronchoalveolar lavage, acetylcysteine

**DOI:** <https://doi.org/10.21203/rs.3.rs-34193/v1>

**License:**   This work is licensed under a Creative Commons Attribution 4.0 International License.

[Read Full License](#)

---

# Abstract

**Object:** To report the successful diagnosis and treatment of a patient with critical condition of novel coronavirus pneumonia (COVID-19) and to summarize its clinical features and airway management experience in successful treatment.

**Methods:** Retrospectively analyzed the successful management of one case of COVID-19 with critical condition combined respiratory failure and discussed the clinical characteristics and airway management of the patient in conjunction with a review of the latest literature.

**Results:** A patient with an anastomotic fistula after radical treatment of esophageal cancer and right-side encapsulated pyopneumothorax was admitted with cough and dyspnea and was diagnosed with novel coronavirus pneumonia and malnutrition by pharyngeal swab nucleic acid test in combination with chest CT. The patient was treated with antibiotics, antiviral and antibacterial medications, respiratory support, expectorant nebulization, and nutritional support, expressed progressive deterioration. Endotracheal intubation and mechanical ventilation were performed since the onset of the type II respiratory failure on the 13th day of admission. The patient had persistent refractory hypercapnia after mechanical ventilation. Based on the treatment mentioned above, combined with repeated bronchoalveolar lavage by using N-acetylcysteine (NAC) inhalation solution, the patient's refractory hypercapnia was gradually improved. It was cured and discharged after being given the mechanical ventilation for 26 days as well as 46 days of hospitalization, currently is surviving well.

**Conclusion:** Patients with severe conditions of novel coronavirus pneumonia often encounter bacterial infection in their later illness-stages. They may suffer respiratory failure and refractory hypercapnia that is difficult to improve due to excessive mucus secretion leading to small airway obstruction. In addition to the use of reasonable antibiotics and symptomatic respiratory support and other treatment, timely artificial airway and repeated bronchoalveolar NAC inhalation solution lavage, expectorant and other airway management are essential for such patients.

## Background

Novel coronavirus pneumonia (Corona Virus Disease 2019, COVID-19) has become a global pandemic and the number of cases and deaths continues to rise. Since the current epidemic in China has been under control, the patients in the hospital who have not yet been discharged are mainly critically conditions of which premonitorily encounter multiple comorbidities of acute respiratory distress syndrome, septic shock, intractable acidosis and multi-organ failure, with significant-high mortality rates(1). The treatment of critically ill novel coronavirus pneumonia often requires invasive respiratory support, and airway management is extremely critical. The clinical data and the evolution of the disease process of a critical novel coronavirus pneumonia patient who has been successfully treated by mechanical ventilation through tracheal intubation in the intensive care isolation ward of Taihe Hospital in Shiyan City (Hubei Medical College Affiliated Hospital) were analyzed and summarized, to provide a

clinical reference for the diagnosis and treatment of critical novel coronavirus pneumonia (COVID–19) patients.

## Case Information

The patient, male, 64 years old, denied the trip to and from Wuhan and the history of contact with patients of a confirmed diagnosis of COVID–19 appeared a dry cough after getting up in the morning on February 16, 2020, and gradually developed shortness of breath and dyspnea. He came to the hospital that night and was admitted to the isolation ward. The patient previously underwent radical resection in the department of thoracic and cardiac surgery in TaiHe hospital of Shiyang city in October 2019 due to esophageal cancer. Anastomotic fistula appeared after the operation in approximately one week, and the gastric tube was placed and retained for more than 2 months. On January 6th, 2020, he was re-admitted to the hospital. A review of the barium meal of the digestive tract and chest CT showed that the fistula was closed, and the gastric tube was removed, the patient was thereby discharged on January 13<sup>th</sup>, 2020. Admission examination: T 36.1 °C, P 81bpm, R 15bpm, BP 96/54 mmHg, SpO<sub>2</sub> 98%. The patient's consciousness was clear, the superficial lymph nodes were not swelling nor enlargement, the breath sounds of both lungs were weak, and that of the right lower lung was more significant. No wet and dry crackles were heard. Outpatient check-up chest CT on February 16<sup>th</sup>, 2020 (Figure 1b) revealed: anastomosis-pleural fistula after esophageal cancer, encapsulated pneumatosis and pleural effusion in the right pleural cavity, the nature of double lung infection to be determined (progression of pneumatosis, pleural effusion and local infection compared to 2020–02–11 (Figure 1a)); chronic bronchitis and emphysema. Outpatient blood check routine showed: WBC 8.95G / L, NE% 95.2%, LY: 0.4G / L, LY%: 2.3%, RBC 3.59T / L, HGB 107g / L, PLT: 389G / L. hs-CRP: 197.59mg / L. ESR: 60mm / h. PCT: 0.32ng / ml. After admission, the blood gas analysis (without oxygen) showed: pH 7.476, PCO<sub>2</sub> 37mmHg, PO<sub>2</sub> 65 mmHg, Lac 1.29mmol/L. The treatment was given in single isolation, anti-infection (Cefotilliar 2g bid), relieving asthma, expectorant, nutritional support. Blood routine on the second day of admission (February 17<sup>th</sup>, 2020) showed: WBC 5.62G/L, NE% 89.7%, LY: 0.44G/L, LY%: 7.8%, RBC 2.89T/L, HGB 85g/L. His lab examination of liver function revealed albumin of 28.9g/L with others normal; renal function, electrolytes, BNP, troponin, myoglobin, PCT were all normal. On 17<sup>th</sup> February, pharyngeal swabs of novel coronavirus RNA examination was positive, novel coronavirus IgG, IgM exams were all negative. The diagnosis of novel coronavirus pneumonia was confirmed, and the patient was transferred to the novel coronary Intensive Care Isolation Unit and was given Arbidol orally, α-interferon nebulized inhaled antiviral treatment as well as traditional Chinese medicine.

The jejunal nutrient tube was recommended for the patient, but the patient's family refused. The Cefoselis was replaced with Tienam combined with moxifloxacin for anti-infection treatment on February 18<sup>th</sup>. On February 19<sup>th</sup>, the throat swab novel coronavirus RNA test was positive. On February 22<sup>th</sup>, the Sputum culture and drug sensitivity test prompted: 1. *Pseudomonas aeruginosa* was found and intermediate to Piperacillin, Ceftazidime, Ticarcillin/rod acid, and was sensitive to other antibiotics; 2 *Staphylococcus aurei* were found and expressed multiple drug resistance. The Patients developed wheezing aggravation

on February 23rd, according to sputum culture results, the Moxifloxacin was replaced with Teicoplanin, and Tienam was continued to use. The blood routine examination of February 24<sup>th</sup> showed: WBC 8.69G/L, LY: 0.53G/L, LY%:6.1% and the result of February 25<sup>th</sup> progressed: WBC 16.39G/L, LY: 0.13G/L, LY%:0.8%, which showed increased leucocytes count and progressive decline of lymphocytes. On February 25<sup>th</sup>, the pharyngeal swab of the novel coronavirus RNA test was still positive. The Chest color ultrasound revealed right enveloping effusion (reduced sound transmission, not suitable for puncture drainage). Since February 25 at solstice on February 27, the patient had an acute exacerbation of intermittent wheezing and was given nasal hyperoxia therapy. Repeated examinations of BNP, troponin, PCT showed normal.

On February 28, the patient's respiratory rate was around 35 times/min, pulse was around 130 times/min, and blood gas analysis reported: pH: 7.361, pCO<sub>2</sub>: 66.3 mmHg, hence the patient was given non-invasive ventilator ventilation, at the same time, the blood gas analysis was performed intermittently which revealed the pCO<sub>2</sub> had not decreased significantly. The patient became unconscious after given noninvasive ventilator ventilation for about 4 hours. Therefore tracheal intubation, as well as mechanical ventilation (V/AC mode, Vt 380ml, PEEP 6cmH<sub>2</sub>O, FiO<sub>2</sub> 95%), was performed. At the beginning of the mechanical ventilation treatment, the ventilator alarmed of airway hypertension (up to 47 cmH<sub>2</sub>O) repeatedly and the blood gas report was reviewed again: pH: 7.240, pCO<sub>2</sub>: 110.3 mmHg. Consequently, the emergency bedside bronchoscopy under tertiary protection was performed and showed yellowish-white purulent secretions within the trachea, left and right bronchi. Mobilized chest X-rays examination revealed that the right side of the enveloping purulent lumen disappeared, and the double lung infection was aggravated (Figure 2a). After the bronchoscopic saline lavage to clear airway secretions, the blood gas analysis reported (Vt 350ml, PEEP 6cmH<sub>2</sub>O, FiO<sub>2</sub> 80%): PaCO<sub>2</sub> 86.6mmHg, which indicated the PaCO<sub>2</sub> was slightly improved but still in high level.

From March 1st to March 11th, bedside bronchoscopy NAC inhalation solution lavage to clean the airway was performed at intervals of 1 day or 2 days: after each negative pressure suction of airway secretion was cleared under bronchoscopy, 10–15 g of NAC solution was infused into each bronchus alternately in the left and right bronchial tubes, retained for 2–3 minutes, and the airway secretion was cleared again by negative pressure suction. During the disease, the blood gas analysis was dynamically reviewed, and the patient's PaCO<sub>2</sub> gradually decreased to the normal range. On March 3, XueBiJing was administrated with a 100ml bid combined with ornidazole 0.5g qd. On March 4, the chest X-ray examination showed that the lung infection had progressed. On March 5th, methylprednisolone 40mg qd was given, and at the same time, the family of the patient finally agreed to place the jejunal nutrition tube and began enteral combined with parenteral joint nutritional support.

The sputum and bronchoscopic lavage fluid of the novel crown virus RNA tests were negative on February 28, March 1, and March 5. Both sputum culture and bronchoscope lavage fluid culture on March 5 indicated the detection of *Pseudomonas aeruginosa*. Re-examination of T lymphocyte subsets on March 7 reported: total T cells (CD3 +) 171 / ul, helper T cells (CD4 +)% 26.47%, CD4 + / CD8 + 0.75, which indicated reduced universally, cytotoxic T cells (CD8 +)% 35.44 %, appeared with increasing; re-

examination of the chest X-ray on March 7 showed that the lung infection was significantly improved (Figure 2b). The patient's blood gas analysis was reviewed on March 8 (SIMV + PSV, PS 12cm20, f 18 times/min, PEEP 6cmH2O, FiO2 50%) and reported: PaCO2 53.9mmHg, which was significantly decreased, the descending antibiotic ladder was changed to Sulperazone combined with levofloxacin. Re-examination of blood gas analysis reported pCO2 of 46.3 mmHg on March 12th, the patient's hypercapnia was significantly improved, and methylprednisolone was reduced to 20 mg qd. On March 17 (31st day of admission, 18 days after endotracheal intubation), the patient began to disengage from the ventilator intermittently. The endotracheal intubation catheter was given an artificial nose intermittently, and the spontaneous breathing test was performed intermittently. Re-examination of chest CT on March 18 (Figure 1c) revealed that the anastomotic pleural fistula after esophageal cancer surgery, the pleural effusion of the right chest cavity decreased compared with previous examinations; the infectious lesions of both lungs were partially absorbed, consequently the methylprednisolone application was terminated. On March 22, the patient again performed bedside bronchoscopy to clear the airway secretions and successfully removed the tracheal intubation, given nasal high-flow oxygen therapy and continued to anti-infection, airway management, nutritional support, immunity enhancement, and respiratory function exercises treatment. On March 28, the chest radiograph was reviewed: the interstitial inflammatory lesions of both lungs were significantly improved (Figure 2c). The patient's inflammation index decreased from Hs-CRP: 197.59mg / L at admission to 22.41mg / L and IL-6 decreased from the initial 94.00pg / ml to 8.17pg / ml. On April 1<sup>st</sup>, the patient was cured and discharged with a jejunal nutrition tube. In the entire diagnosis and treatment process, patients received a total of 1700ml of plasma, including 600ml of plasma of convalescent patients with novel coronavirus pneumonia, 10U of red blood cells, 300g of albumin, and 50g of static C, and 16mg of thymalfasin during the recovery period.

## Discussion And Conclusions

In this case, the patient was admitted to the hospital with cough and respiratory distress, although denying a clear history of epidemic exposure, the patient described a family of three members (grandmother, daughter and granddaughter) of a neighboring family about 300 m apart from him was diagnosed with novel coronavirus pneumonia 10 days before his onset, in which the neighbor's daughter returned from Wuhan in late January, the patient lived with his daughter and son-in-law, and his family never had a confirmed case. The analysis of the etiology may be related to the underlying disease, weak resistance. The patient developed exacerbated dyspnea on the 7th day of the onset, and mechanical ventilation by tracheal intubation was performed 13 days after the occurrence. According to the Seventh Trial Version of the Novel Coronavirus Pneumonia Treatment Protocol, the patient was diagnosed with a clear critical category for novel coronavirus pneumonia typing. Studies have shown that(2-5), the risk of infection is higher in elderly patients with combined pulmonary and cardiac underlying diseases and diabetes mellitus, and the mortality rate is higher in older men with combined underlying diseases; in this case, the patient with combined chronic bronchopneumonia and emphysema, and also had anastomotic pleural fistula after radical treatment of esophageal cancer, right-sided encapsulated pyopneumothorax, and malnutrition, with risk factors for serious illness, which significantly increased the difficulty of

treatment. The Patient showed a progressive decrease in blood lymphocyte count after admission, with a significant increase in IL-6 and a significant decrease in CD3+, CD4+/CD8+, indicating high levels of inflammation, severe disease severity, and severely impaired immune function, consistent with the available studies(6-8).

In this case, as the patient's condition developed and progressed, the patient's diagnosis, which was based on imaging, blood gas analysis and other tests, had been considered secondary bronchial fistula, bacterial lung infection, and ARDS: persistent carbon dioxide retention and hypercarbonemia after mechanical ventilation by endotracheal intubation. However, the clearance of airway secretions does not improve hypercarbonemia well, therefore, in conjunction with a review of the literature to consider small airway mucosal embolism secondary to ARDS due to novel coronavirus infection and secondary bacterial infection, studies have shown that most patients with novel coronavirus pneumonia encountered the problem of sputum/mucus excess. The autopsy report of the death of a patient with novel coronavirus pneumonia showed that(9-11): the airway of the patient with novel coronavirus pneumonia showed a large amount of mucus secretion, and the section showed a large amount of mucus secretion spilled from the alveoli; the histological findings showed that(10): the patient had diffuse alveolar injury of both lungs with cellular fibrous mucinous exudation, all of which were visible interstitial lymphocyte-based mononuclear cell inflammatory infiltration.

As a mucolytic agent, NAC not only has the effect of directly dissolving mucus expectorant but also has the effect of anti-inflammatory, antioxidant, increasing the secretion and activity of active substances in the lung(12-15). A large number of free radicals are produced in ARDS patients. Endogenous antioxidant substances may reduce the damage to target cells, lung interstitial fibrosis. Recommendations for Nebulized Inhalation Therapy for Patients with Novel Coronavirus Pneumonia(16)also recommend NAC inhalation therapy. Some scholars have applied NAC nebulized inhalation solution diluted as bronchoscopic lavage solution for patients with severe pneumonia with good results. Besides, N-acetylcysteine injection is used for the treatment of liver failure at an intravenous dose of 8 g/day for 45 days. The treatment protocol was based on the above analysis of the condition and the available literature references. In this case, the patient underwent repeated bedside bronchoscopic administration of large doses (10-15 g) of NAC nebulized inhalation solution for airway irrigation. The gradual improvement of the patient's hypercarbonemia and the apparent improvement of the absorption of the lung infection of the patient sufficiently indicated that repeated airway management by bronchoscopic NAC inhalation solution lavage might play a decisive role in the successful treatment. This case is the first report of the use of high-dose NAC nebulized inhalation liquid as lavage fluid in the airway. Although there is a certain literature base, its effect on local airway mucosa, lung absorption, and effects on other human organs after absorption is yet to be demonstrated. In conclusion, a large sample study of the reasonable dosage, safety and efficacy of N-acetylcysteine for bronchoscopic lavage therapy is urgently needed!

During mechanical ventilation, the patient developed persistent hypercarbonemia for more than 1 week, which was analyzed in two ways: □. The main reason: the initial ventilator repeatedly indicated airway

hypertension alarm and plenty of mucus could be seen under bronchoscopy. The primary consideration is related to the excessive mucus blockage in the airway and insufficient alveolar ventilation. □. During subsequent mechanical ventilation, the patient was given a continuous lung-protective ventilation strategy to reduce ventilator-associated lung injury by giving a small tidal volume and ensuring a platform pressure of  $\leq 30$  cmH<sub>2</sub>O as much as possible, resulting in a “permissive hypercarbonemia” ventilation strategy. Permissive hypercarbonemia is defined as(17): in the treatment of respiratory diseases, a small tidal volume (6–8ml/kg) and low minute ventilation are used to allow a slight increase in arterial blood carbon dioxide partial pressure (PaCO<sub>2</sub> <80–100mmHg) and a certain degree of respiratory acidosis, to avoid pressure-volume injuries(18). Studies have shown that for ARDS, the efficacy was significantly better in the small tidal volume ventilation mild hypercarbonation group than in the high tidal volume ventilation group. Nevertheless, the risk of harm and death from persistent hypercarbonemia is also very high(19,20). Consequently, repeated bronchoscopic lavage in this patient relieved the mucus blockage in the patient’s airway and improved the hypercarbonemia caused by insufficient effective alveolar ventilation. The patient was considered for ECMO respiratory support during persistent hypercarbonemia according to the timing of ECMO initiation(21), but considering that the patient’s PaO<sub>2</sub> was maintainable and the patient had a combined radical esophageal carcinoma, anastomotic-pulmonary fistula, and a poor prognosis, the PaCO<sub>2</sub> showed a trend of gradual improvement after repeated bedside bronchoscopic lavage, and eventually, ECMO was not initiated.

Repeated sputum and bronchoscopic lavage cultures of *Pseudomonas aeruginosa* copper-green in this patient suggested clear secondary nosocomial infections, which is consistent with the conclusion of the clinical characteristics of the existing critically ill novel coronavirus pneumonia prone to secondary nosocomial infection.(22) This patient had a history of esophageal cancer surgery, anastomotic-pleural fistula, and chronic obstructive pulmonary disease, combined with novel coronavirus pneumonia, secondary bronchial fistula, ARDS, complicated with hypoproteinemia, and multiple organ dysfunction. The disease itself suggested a low probability of cure. However, the patient was eventually cured and discharged and is currently surviving in good condition. The main experience of successful treatment is summarized as follows: □ Repeated bedside bronchoscopy with a large dose of 10–15 g / time of NAC nebulized inhalation solution lavage combined with routine nebulization and sputum suction airway management. □ Reasonable and invasive respiration support. □ Reasonable anti-infective treatment. □ Comprehensive nutritional support, immunotherapy, exceptional medical management and other comprehensive medical investment.

In addition, during the initial rescue and the first two bedside bronchoscope lavages, because the hospital does not have a positive pressure head mask, the doctor could only perform under the protection of protective clothing + goggles + face screen during the lavage process. From hospital admission to discharge, there was no case of medical staff infected with the novel coronavirus. It shows that for patients with novel coronavirus pneumonia, bedside bronchoscopy lavage may not necessarily require a positive pressure head mask. As long as the third level of protection is done, the infection can be avoided.

# Abbreviations

Corona Virus Disease 2019, COVID–19

# Declarations

We declare no competing interests. Consent for publication, indeed the ethics approval and consent to participate were achieved. The data and materials are available upon request.

Authors' contributions:

Guoshi Luo, Xin Qian and Chenglin Wu were in charge of the bronchoscopic lavage. Yijun Tang and Meifang Wang were responsible for the whole clinical course. Biyu Chen was responsible for the collection of patient data.

Yan Liu and Kun Lu draft the manuscript. What's more, Elaine Lai-Han Leung draft the manuscript and supervise the work.

Acknowledgements:

This study was funded by the Educational Commission of Hubei Province of China (Grant number D20152104) □ Taihe funding (Grant number 2019JJXM007) and The Science and Technology Development Fund, Macau SAR □ File no. 0002/2019/APD □. We thank all patients involved in the study.

# References

1. Wang D, Hu B, Hu C, et al. Clinical Characteristics of 138 Hospitalized Patients With 2019 Novel Coronavirus-Infected Pneumonia in Wuhan, China. *JAMA*. 2020:E1-E9.
2. Rothe C, Schunk M, Sothmann P, et al. Transmission of 2019-nCoV Infection from an Asymptomatic Contact in Germany. *New England Journal of Medicine*. 2020;382:970–1.
3. WHO. who.int-Coronavirus disease COVID–19 advice for the public Myth busters. 2020. <https://www.who.int/emergencies/diseases/novel-coonavirus-2019/advice-for-public/myth-busters>.
4. Yang Y, Lu Q, Liu M, et al. Epidemiological and clinical features of the 2019 novel coronavirus outbreak in China. 2020.
5. Guan W-j, Ni Z-y, Hu Y, et al. Clinical characteristics of 2019 novel coronavirus infection in China. medRxiv 2020:2020.02.06.20020974.
6. Liu Y, Yang Y, Zhang C, et al. Clinical and biochemical indexes from 2019-nCoV infected patients linked to viral loads and lung injury. *Sci China Life Sci*. 2020;63:364–74.
7. Huang C, Wang Y, Li X, et al. Clinical features of patients infected with 2019 novel coronavirus in Wuhan, China. *Lancet*. 2020;395:497–506.

8. Wan S, Yi Q, Fan S, et al. Characteristics of lymphocyte subsets and cytokines in peripheral blood of 123 hospitalized patients with 2019 novel coronavirus pneumonia (NCP). medRxiv 2020:2020.02.10.20021832.
9. Tian S, Hu W, Niu L, et al. Pulmonary Pathology of Early-Phase 2019 Novel Coronavirus (COVID-19) Pneumonia in Two Patients With Lung Cancer. *Journal of Thoracic Oncology*. 2020.
10. Xu Z, Shi L, Wang Y, et al. Pathological findings of COVID-19 associated with acute respiratory distress syndrome. *The Lancet Respiratory Medicine*. 2020;8:420-2.
11. Liu Q, Wang RS, Qu GQ, et al. Gross examination report of a COVID-19 death autopsy. *Fa Yi Xue Za Zhi*. 2020;36:21-3.
12. Hamzeh N, Li L, Barkes B, et al. The effect of an oral anti-oxidant, N-Acetyl-cysteine, on inflammatory and oxidative markers in pulmonary sarcoidosis. *Respir Med*. 2016;112:106-11.
13. Wu C, Luo Z, Pang B, et al. Associations of Pulmonary Fibrosis with Peripheral Blood Th1/Th2 Cell Imbalance and EBF3 Gene Methylation in Uygur Pigeon Breeder's Lung Patients. *Cell Physiol Biochem*. 2018;47:1141-51.
14. Calzetta L, Matera MG, Rogliani P, et al. Multifaceted activity of N-acetyl-l-cysteine in chronic obstructive pulmonary disease. *Expert Review of Respiratory Medicine*. 2018;12:693-708.
15. Zhang H. The effectiveness of N-acetylcysteine for an adult case of pulmonary alveolar proteinosis: A case report. *Respir Med Case Rep*. 2019;28:100883.
16. Ni Z., Luo FM., WANG JM., et al. China's novel coronavirus pneumonia patients with aerosol inhalation therapy. *Chinese Journal of respiratory and critical care*. 2020;19:120-4.
17. Laffey JG, Kavanagh BP. Carbon dioxide and the critically ill—too little of a good thing? *The Lancet*. 1999;354:1283-6.
18. RG. B, PN. L, N. M, et al. Higher versus lower positive end-expiratory pressures in patients with the acute respiratory distress syndrome. *The new england journal of medicine*. 2004;351:327-36.
19. Nin N, Muriel A, Penuelas O, et al. Severe hypercapnia and outcome of mechanically ventilated patients with moderate or severe acute respiratory distress syndrome. *Intensive Care Med*. 2017;43:200-8.
20. Tiruvoipati R, Pilcher D, Buscher H, et al. Effects of Hypercapnia and Hypercapnic Acidosis on Hospital Mortality in Mechanically Ventilated Patients. *Crit Care Med*. 2017;45:e649-e56.
21. ELSO. ELSO Guidelines For Adult Respiratory Failure. 2017. <https://www.else.org/Resources/Guidelines>.
22. Li K, Wu J, Wu F, et al. The Clinical and Chest CT Features Associated with Severe and Critical COVID-19 Pneumonia. *Invest Radiol*. 2020.

## Figures



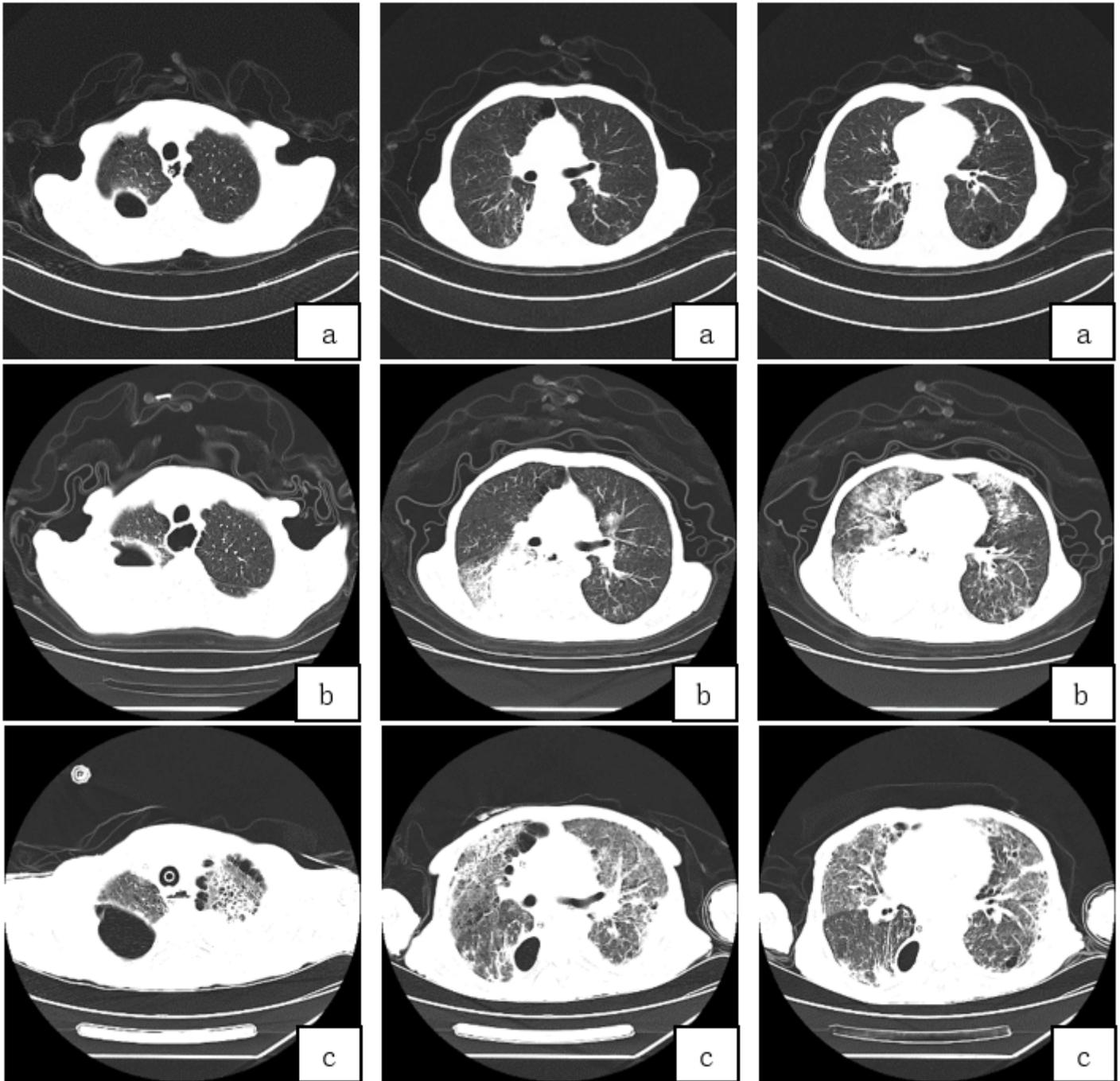

**Figure 1**

CT examination of previous 01-11 (a), 02-16 (b) at admission and 03-18 (c) after disengagement from the ventilator



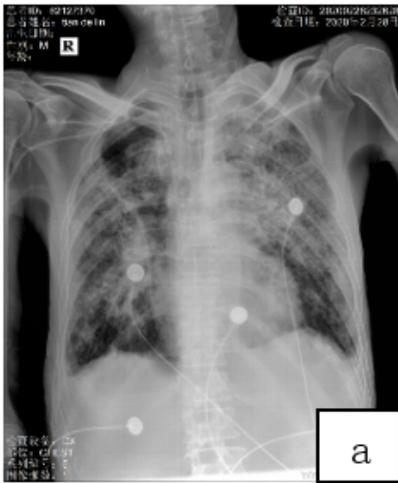

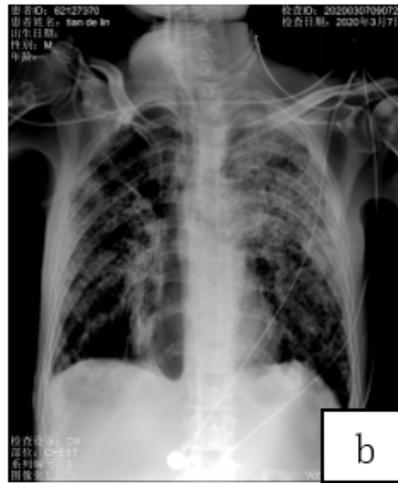

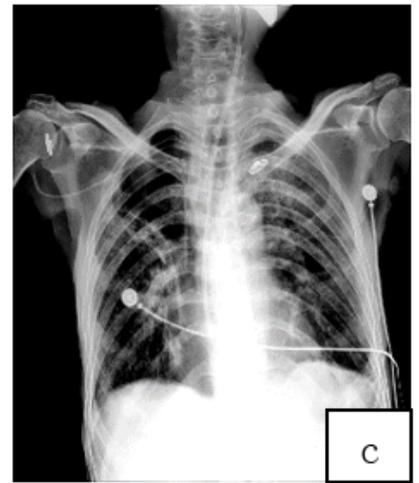

**Figure 2**

Comparison of 02-28 (a) after tracheal intubation, 03-07 (b) more than 1 week after intubation and 03-28 chest radiograph before discharge